

A possible new syndrome with double endocrine tumors in association with an unprecedented type of familial heart-hand syndrome: a case report

著者	Demura Masashi, Yoneda Takashi, Karashima Shigehiro, Higashikata Toshinori, Mabuchi Hiroshi, Kawano Mitsuhiro, Yamagishi Masakazu, Takeda Yoshiyu
journal or publication title	Journal of Medical Case Reports
volume	4
page range	347
year	2010-10-29
URL	http://hdl.handle.net/2297/48399

doi: 10.1186/1752-1947-4-347

CASE REPORT

Open Access

A possible new syndrome with double endocrine tumors in association with an unprecedented type of familial heart-hand syndrome: a case report

Masashi Demura¹, Takashi Yoneda¹, Shigehiro Karashima¹, Toshinori Higashikata², Hiroshi Mabuchi³, Mitsuhiro Kawano⁴, Masakazu Yamagishi⁵, Yoshiyu Takeda^{1*}

Abstract

Introduction: The combination of a pituitary prolactinoma and an aldosterone-producing adrenal adenoma is extremely rare. To the best of our knowledge, double endocrine tumors in association with heart-hand syndrome have not previously been reported.

Case presentation: A 21-year-old Japanese woman presented with galactorrhea and decreased visual acuity. A large pituitary adenoma with an increased level of serum prolactin was apparent by computed tomography. She additionally showed mild hypertension (136/90 mmHg) accompanied by hypokalemia. The plasma aldosterone concentration was increased. Computed tomography showed a mass in the right adrenal gland. No other tumors were found despite extensive imaging studies. Physical and radiographic examinations showed skeletal malformations of the hands and feet, including hypoplasia of the first digit in all four limbs. An atrial septal defect was demonstrated by echocardiography. Similar digital and cardiac abnormalities were detected in our patient's father, and a clinical diagnosis of hereditary heart-hand syndrome was made.

Conclusion: No established heart-hand syndrome was wholly compatible with the family's phenotype. Her father had no obvious endocrine tumors, implying that the parent of transmission determined variable phenotypic expression of the disease: heart-hand syndrome with multiple endocrine tumors from the paternal transmission or no endocrine tumor from the maternal transmission. This suggests that the gene or genes responsible for the disease may be under tissue-specific imprinting control.

Introduction

The multiple endocrine neoplasia (MEN) syndrome is characterized by the occurrence of tumors involving two or more endocrine glands within a single patient. There are two major forms of MEN, type 1 and 2. MEN1 is characterized by the combined occurrence of tumors of the parathyroids, pancreatic islet cells, and anterior pituitary. MEN2 describes the association of medullary thyroid carcinoma, pheochromocytomas, and parathyroid tumors. MEN1 is caused by mutation in the *MEN1*

gene, while MEN2 is caused by mutation in the *RET* gene [1].

Heart-hand syndromes are a broad category of diseases [2]. The most common form is Holt-Oram syndrome (HOS; MIM No. 142900) caused by a loss-of-function mutation in the *TBX5* gene located on chromosome 12q24.1 (heart-hand syndrome I) [3]. Diagnosis is based on skeletal abnormalities with a pre-axial radial ray distribution as well as cardiac malformations that typically include atrial and/or ventricular septal defects and arterioventricular nodal dysfunction. Skeletal malformations are limited to the upper limbs. Other forms of heart-hand syndrome have been described [4-8].

* Correspondence: takeday@med.kanazawa-u.ac.jp

¹Division of Endocrinology and Hypertension, Department of Internal Medicine, Graduate School of Medical Science, Kanazawa University, 13-1 Takara-machi, Kanazawa, 920-8641, Japan

Full list of author information is available at the end of the article

Case presentation

A 21-year-old Japanese woman presented to our clinic with galactorrhea and decreased visual acuity in the left eye. She was a full-term baby and was delivered after an uncomplicated pregnancy. A heart murmur was detected at age 17. She is 165 cm tall and weighs 52 kg. Physical and radiographic examinations showed skeletal malformations of the hands and feet, including hypoplasia of the first digit in all four limbs (Figure 1a,b). Symmetric phalangeal hypoplasia was observed. An atrial septal defect was demonstrated by echocardiography, with no electrocardiographic evidence of a conduction disturbance (Figure 1c). No additional clinical or radiologic abnormalities were present. Similar digital and cardiac abnormalities were detected in our patient's father (Figure 1d,e), and a clinical diagnosis of hereditary heart-hand syndrome was made. However, no established heart-hand syndrome was wholly compatible with our patient's phenotype.

The serum prolactin concentration was increased (1751 ng/mL; normal, 1.4 to 14.6), and a large pituitary adenoma was apparent on computed tomography (CT). Our patient underwent trans-sphenoidal surgery, which accomplished removal of about 50 percent of this prolactin-secreting tumor (prolactinoma). However, galactorrhea and hyperprolactinemia (200 ng/mL) persisted. Administration of bromocriptine ameliorated these abnormalities.

Our patient additionally showed stage 1 hypertension (JNC 7, 136/90 mmHg) accompanied by hypokalemia (serum potassium, 2.6 mEq/L). The plasma aldosterone concentration was increased (738.4 pg/mL; normal, 20.0 to 130.0), and plasma renin concentration was decreased (less than 2.0 pg/mL; normal, 2.5 to 21.4). CT disclosed a mass in the right adrenal gland. The tumor was resected and diagnosed histologically as adrenocortical adenoma. Hypertension, hypokalemia, and hyporeninemic hyperaldosteronemia all resolved upon resection,

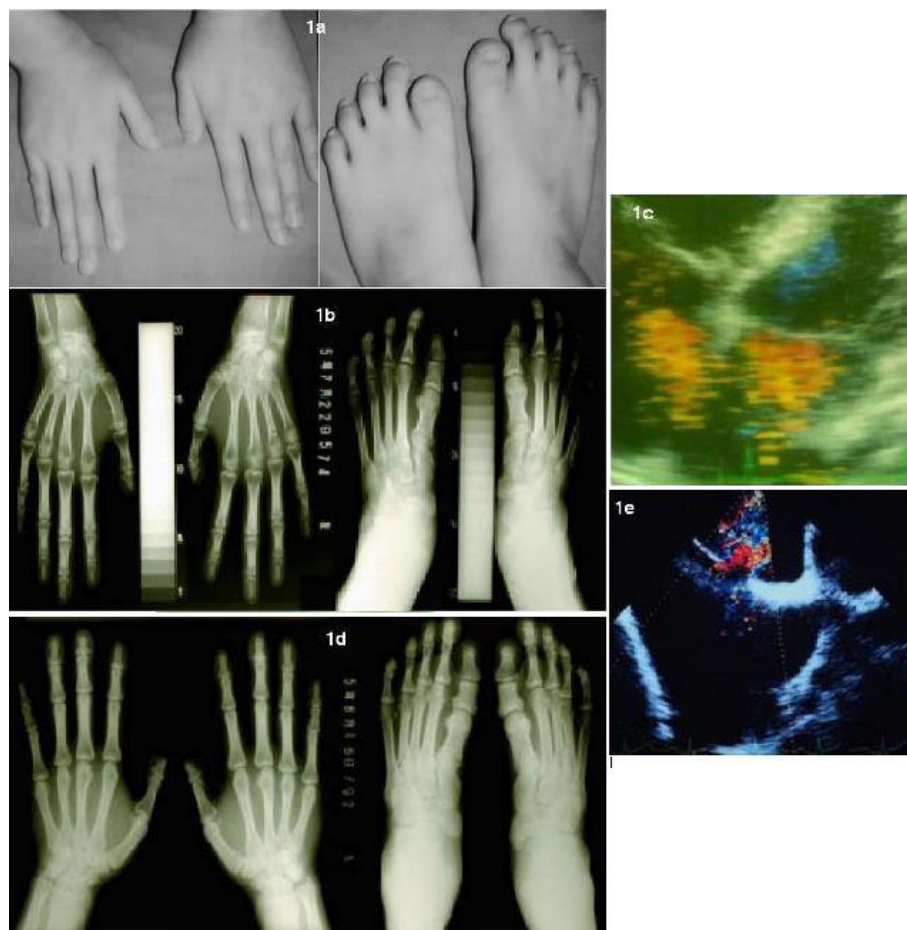

Figure 1 Patient's phenotype. (a) Photograph of both hands and feet of our patient. (b) Roentgenogram of the patient's hands and feet. (c) Echocardiogram of the patient (d) Roentgenogram of her father's hands and feet. (e) Echocardiogram of her father. Note symmetric hypoplasia of the first digit in both our patient and her father. Asterisk (*) displays ASD. RA, right atrium. LA, light atrium.

and a diagnosis of aldosterone-producing adenoma was made. No other tumors were found despite extensive imaging studies. The combination of prolactinoma and aldosterone-producing adenoma does not correspond to any known multiple-endocrine-tumor syndrome.

Except with respect to lower-limb abnormalities, the individuals here described closely resembled the HOS phenotype. Considering the possibility of contiguous gene syndrome, mutational analysis concerning the *TBX5* gene was performed in our patient. By metaphase chromosomal analysis her karyotype was 46,XX (normal female) and G-banding of the prometaphase chromosome 12 in peripheral lymphocytes was also normal. We next analyzed transcripts of the *TBX5* gene in lymphoblast cells (LBC). Only a novel splice-variant of the *TBX5* mRNA omitting exon 2 (DDBJ Accession No. AB051068) was expressed in both our patient and normal subjects; direct sequencing of *TBX5* cDNA from our patient's LBC disclosed no mutation. Complete gene deletion was unlikely because of absence of allelic loss on 12q24.1 as determined using a polymorphic marker of intron 2 (D12S1646). These various findings argued strongly against a mutation of the *TBX5* gene.

Despite no report on identified *MEN1* mutations in patients with a prolactinoma and an aldosterone-producing adenoma, the rare combination of tumors might occur in the *MEN1* patients. Mutational analysis, however, showed no mutation in the *MEN1* gene. She possessed two alleles of polymorphic markers of PYGM and D11S4946, showing no loss of heterozygosity on the *MEN1* locus.

Conclusion

We report the case of a female patient with double endocrine tumors (prolactinoma and aldosterone-producing adenoma) in association with familial heart-hand syndrome. A combination of prolactinoma and aldosterone-producing adenoma was rare [9]. We found no mutation in the *TBX5* and *MEN1* genes. These findings suggested that another genetic factor was involved in the complex of double endocrine tumors, atrial septal defect and pre-axial brachydactyly in this family.

Recent studies have indicated that *Tbx5* is important for normal development of the upper limb in the chick, while *Tbx4* is important for the lower limb [10]. Upstream regulatory genes for *TBX4* (on chromosome 16) and for *TBX5* may be involved in the present case.

Prolactinoma and aldosterone-producing adenoma, an extremely rare combination of endocrine tumors, were present in the proband but not in the father (Figure 2). Many genes are imprinted in a tissue-specific manner, with monoallelic expression in some cell types and biallelic expression in others. Paternal inheritance of a mutation at some imprinted locus could lead to heart-



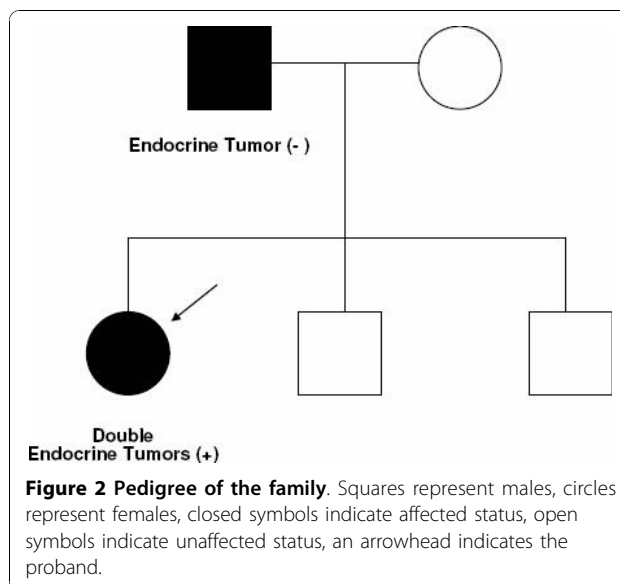

hand syndrome plus endocrine tumors while maternal inheritance of the same mutation could lead to heart-hand syndrome without endocrine tumors.

Since inheritance of these tumors is not obvious in our proband, she may exhibit multiple genetic disorders. We, however, suspect that she had a germ-line mutation of an unknown gene associated with endocrine tumorigenesis under tissue-specific imprinting control. We speculate that a close association might exist in some other patients between a novel type of heart-hand syndrome and rare combinations of endocrine tumors.

Consent

Written informed consent was obtained from the patient and her father for publication of this case report and any accompanying images. A copy of the written consent is available for review by the journal's Editor-in-Chief.

Acknowledgements

The authors express their deepest appreciation to the patient and her family.

Author details

¹Division of Endocrinology and Hypertension, Department of Internal Medicine, Graduate School of Medical Science, Kanazawa University, 13-1 Takara-machi, Kanazawa, 920-8641, Japan. ²Department of Internal Medicine, Komatsu Municipal Hospital, HO-60 Mukai Moto-ori-machi, Komatsu, Japan. ³Department of Lipidology, Graduate School of Medical Science, Kanazawa University Graduate School of Medical Science, Kanazawa University, 13-1 Takara-machi, Kanazawa, 920-8641, Japan. ⁴Division of Rheumatology, Department of Internal Medicine, Graduate School of Medical Science, Kanazawa University, 13-1 Takara-machi, Kanazawa, 920-8641, Japan. ⁵Division of Cardiology, Department of Internal Medicine, Graduate School of Medical Science, Kanazawa University, 13-1 Takara-machi, Kanazawa, 920-8641, Japan.

Authors' contributions

MD had primary responsibility for drafting the manuscript. TY, TH, HM, and YT contributed to patient's evaluation. MD, SK, and MK performed genetic

testing for HOS, and MEN1. TY, TH, HM, MY, and YT were involved in the patient's clinical assessment and treatment. All authors read and approved the final manuscript.

Competing interests

The authors declare that they have no competing interests.

Received: 4 November 2009 Accepted: 29 October 2010

Published: 29 October 2010

References

1. Thakker RV: **Multiple endocrine neoplasia-syndromes of the twentieth century.** *J Clin Endocrinol Metab* 1998, **83**(8):2617-2620.
2. Basson CT, Solomon SD, Weissman B, MacRae CA, Poznanski AK, Prieto F, Ruiz de la Fuente S, Pease WE, Levin SE, Holmes LB, Seidman JG, Seidman CE: **Genetic heterogeneity of heart-hand syndromes.** *Circulation* 1995, **91**(5):1326-1329.
3. Li QY, Newbury-Ecob RA, Terrett JA, Wilson DI, Curtis AR, Yi CH, Gebuhr T, Bullen PJ, Robson SC, Strachan T, Bonnet D, Lyonnet S, Young ID, Raeburn JA, Buckler AJ, Law DJ, Brook JD: **Holt-Oram syndrome is caused by mutations in TBX5, a member of the Brachyury (T) gene family.** *Nat Genet* 1997, **15**(1):21-29.
4. Temtamy SA, McKusick VA: **The genetics of hand malformations.** *Birth Defects Orig Artic Ser* 1978, **14**(3):1-619.
5. Silengo MC, Biagioli M, Guala A, Lopez-Bell G, Lala R: **Heart-hand syndrome II. A report of Tabatznik syndrome with new findings.** *Clin Genet* 1990, **38**(2):105-113.
6. Ruiz de la Fuente S, Prieto F: **Heart-hand syndrome. III. A new syndrome in three generations.** *Hum Genet* 1980, **55**(1):43-47.
7. Sinkovec M, Petrovic D, Volk M, Peterlin B: **Familial progressive sinoatrial and atrioventricular conduction disease of adult onset with sudden death, dilated cardiomyopathy, and brachydactyly. A new type of heart-hand syndrome?** *Clin Genet* 2005, **68**(2):155-160.
8. Nemeč J, Heifetz S: **Persistence of left supracardinal vein in an adult patient with heart-hand syndrome and cardiac pacemaker.** *Congenit Heart Dis* 2008, **3**(3):219-222.
9. Demura R, Naruse M, Isawa M, Onoda N, Naruse K, Yamakado M, Demura H: **A patient with a prolactinoma associated with an aldosterone producing adrenal adenoma: differences in dopaminergic regulation of PRL and aldosterone secretion.** *Endocrinol Jpn* 1992, **39**(2):169-176.
10. Takeuchi JK, Koshiba-Takeuchi K, Matsumoto K, Vogel-Hopker A, Naitoh-Matsuo M, Ogura K, Takahashi N, Yasuda K, Ogura T: **Tbx5 and Tbx4 genes determine the wing/leg identity of limb buds.** *Nature* 1999, **398**(6730):810-814.

doi:10.1186/1752-1947-4-347

Cite this article as: Demura et al.: A possible new syndrome with double endocrine tumors in association with an unprecedented type of familial heart-hand syndrome: a case report. *Journal of Medical Case Reports* 2010 **4**:347.

Submit your next manuscript to BioMed Central
and take full advantage of:

- Convenient online submission
- Thorough peer review
- No space constraints or color figure charges
- Immediate publication on acceptance
- Inclusion in PubMed, CAS, Scopus and Google Scholar
- Research which is freely available for redistribution

Submit your manuscript at
www.biomedcentral.com/submit

