Aplastic anemia successfully treated with rituximab: The possible role of aplastic anemia-associated autoantibodies as a marker for response

Title: Aplastic anemia successfully treated with rituximab: The possible role of aplastic

anemia-associated autoantibodies as a marker for response

Hiroyuki Takamatsu[1], Hiroshi Yagasaki[6], Yoshiyuki Takahashi[5], Asahito Hama[5], Yutaka

Saikawa[4], Akihiro Yachie[2], Shoichi Koizumi[3], Seiji Kojima[5] and Shinji Nakao[1]

1) Department of Hematology, School of Medicine, Institute of Medical, Pharmaceutical and

Health Sciences, Kanazawa University, 13-1 Takaramachi, Kanazawa, Ishikawa 920-8641,

Japan

2) Department of Pediatrics, School of Medicine, Institute of Medical, Pharmaceutical and

Health Sciences, Kanazawa University, 13-1 Takaramachi, Kanazawa, Ishikawa 920-8641,

Japan

3) Research Center for Child Mental Development, Kanazawa University, 13-1 Takaramachi,

Kanazawa, Ishikawa 920-8641, Japan

4) Department of Pediatrics, Kanazawa Medical University, 1-1 Daigaku, Uchinada, Ishikawa

920-0293, Japan

5) Department of Pediatrics, Nagoya University Graduate   School of Medicine, 65

Tsurumai-cho, Showa-ku, Nagoya, Aichi 466-8550, Japan

6) Department of Pediatrics, School of Medicine, Nihon University, Itabashi-ku, Tokyo

173-8610, Japan

Running Title: AA successfully treated with rituximab

Type of manuscript: Case report

Corresponding Author:

Hiroyuki Takamatsu, MD, PhD

Department of Hematology, School of Medicine, Institute of Medical, Pharmaceutical and

Health Sciences, Kanazawa University, 13-1 Takaramachi, Kanazawa, Ishikawa 920-8641,

Japan;

Phone: +81-76-265-2273

E-mail: takamaz@med3.m.kanazawa-u.ac.jp

Abstract

A 1-year-old Japanese male developed hepatitis-associated aplastic anemia (AA) and

anti-thymocyte globulin (ATG) plus cyclosporine A (CsA) was administered without any

appreciable effects.　Laboratory examination of the patient's serum obtained before therapy

revealed various autoantibodies, such as PA-IgG, anti-platelets, anti-single-stranded DNA

(ssDNA), and anti-double-stranded DNA (dsDNA) antibodies (Abs) in addition to

anti-DRS-1 Abs and anti-moesin Abs, both of which are known to be detectable in

approximately 40% of all patients presenting with AA.　He was therefore treated with 17.5

mg/kg/d rituximab 5.5 months after ATG/CsA therapy.　The same rituximab therapy was

repeated 3 times once a month thereafter.　His neutrophil counts started to increase 50 days

after the first rituximab therapy and he achieved a complete remission at 16 months after the

last rituximab administration.　All of the autoantibodies including anti-ssDNA, dsDNA,

DRS-1 and moesin Abs became undetectable when he attained the remission.　Anti-CD20

monoclonal antibody therapy may be effective in a subset of patients with AA characterized

by the presence of autoantibodies.

Key words: Aplastic anemia; Rituximab; autoantibody

Rituximab, a chimeric human/mouse monoclonal antibody targeting the CD20 antigen, has

been successfully used for treatments of various autoimmune hematologic diseases such as

immune thrombocytopenic purpura (ITP), autoimmune hemolytic anemia (AIHA) and

thrombotic thrombocytopenic purpura (TTP) (1-6).   In this case report, we describe a child

with aplastic anemia (AA) who failed to respond to a first course of anti-thymocyte globulin

(ATG) plus cyclosporine A (CsA) therapy but later improved with rituximab treatment.   To

our knowledge, this is the first pediatric AA case which was successfully treated with

rituximab.

Method

Detection of anti-DRS-1 and anti-moesin autoantibodies by Western blotting analysis

Approximately 5 μg of recombinant native DRS-1 or moesin protein per lane were

electrophoresed in a 12% polyacrylamide gel and transferred to a PVDF membrane.   The

membrane was incubated in 3% BSA-PBS containing serum diluted 1:200 from this AA

patient or a healthy individual (7, 8).

Case report

A 15-month-old Japanese male was admitted to a nearby hospital due to a high fever and

intraoral bleeding in February of 2006.   He was born to healthy nonconsanguineous parents

and was normally nourished.   The family history did not include hematologic or malignant

diseases.   Physical examination on admission showed petechiae and no splenomegaly, and

the liver was palpable 2 cm below the right costal arch.   His complete blood count (CBC)

showed a red blood cell (RBC) count of 3.71 x 10^{12}/L and hemoglobin (Hb) level of 11.0

g/dL.   A white blood cell (WBC) count of 21.3 x 10^9 /L with a differential count of

eosinophils 0%, basophils 0%, neutrophils 50%, lymphocytes 47%, and monocytes 3%, and

a platelet count of 9.0 x 10^9/L.   Bone marrow (BM) aspiration and biopsy showed a slight

hypoplasia with relatively reduced granulocytes.   No signs of myelodysplasia or an increase

in the number of atypical cells were observed.   The G-banding of 20 metaphase BM cells

showed all cells to be a normal karyotype, 46, XY.   No Abs specific to viruses were found,

including the hepatitis A virus, hepatitis B virus, hepatitis C virus, Epstein-Barr virus or

parvovirus B19 other than anti-cytomegalovirus IgG Abs.   Autoantibody screening revealed

the presence of Abs against smooth muscle, cardiolipin, single-stranded DNA (ssDNA),

double-stranded DNA (dsDNA), SS-A, SS-B, Sm, platelets, and PA-IgG.   Anti-liver/kidney

microsome type 1 Abs were of a borderline titer, but all of antinuclear Abs, rheumatoid factor

and anti-neutrophil Abs were negative.   The haptoglobin level was within the normal range.

Blood chemistry revealed abnormal values as follows: IgG 2035 mg/dL (normal range 820–1740 mg/dL), AST 203 IU/L (normal range 10–40 IU/L), ALT 609 IU/L (normal range 5–40 IU/L), LDH 304 IU/L (normal range 115–210 IU/L), ALP 838 IU/L (normal range 104–338 IU/L) and T-bil 1.3 mg/dL (normal range 0.2–1.0 mg/dL).   A contrast-enhanced CT study of the patient's abdomen was normal.   He was diagnosed to have autoimmune hepatitis (AIH) with ITP.   Bolus methylprednisolone (250 mg/d for 3 days) followed by prednisolone (2 mg/kg/d) and high-dose IVIG (0.4 g/kg/day) for 5 days were administered from March 18th, 2006.   His AIH resolved in 4 weeks but pancytopenia further progressed, necessitating frequent RBC and platelet transfusion.   On June 29th 2006, a CBC showed a RBC count of 2.47 x 10^{12}/L and Hb 7.5 g/dL, and a reticulocyte count of 8.0 x 10^9/L, a WBC count of 2.3 x 10^9 /L with eosinophils 1%, basophils 0%, neutrophils 6%, lymphocytes 92%, and monocytes 1%, a neutrophil count of 0.1 x 10^9/L and a platelet count of 58 x 10^9/L.   BM

aspiration and biopsy showed a severe hypocellularity with fatty change.   The G-banding of

7 metaphase BM cells showed all cells to have a normal karyotype, 46, XY.   Very severe

AA was diagnosed (Fig. 1A).   Abs specific to DRS-1 and moesin, which are detectable in

approximately 40% of patients with AA (7, 8), were positive in the serum of this patient.   No

increase in the glycophosphatidylinositol-anchored protein–deficient erythrocytes and

granulocytes was observed.   On July 5th 2006, ATG (Lymphoglobuline; Aventis Behring,

King of Prussia, PA; 15 mg/[kg/day], 5 days) plus cyclosporine (CsA; Novartis, Basel,

Switzerland; 4-12 mg/[kg/day]) was administered according to the standard protocol (9), but

no increases in blood cells count were observed 5.5 months later (Fig. 1B).   HLA-identical

donors were unavailable from the Japan Marrow Donor Program either.   Because the patient

was positive for various autoantibodies, the effect of anti-B cell therapy was anticipated.

Therefore, 17.5 mg/kg/d of rituximab was started from December 19th of 2006, 5.5 months

after ATG therapy.   A CBC showed a RBC count of 2.33 x 10^{12}/L and Hb 6.5 g/dL, and a

reticulocyte count of 4.0 x 10^9/L, a WBC count of 2.0 x 10^9 /L, a neutrophil count of 0.2 x 10^9

/L and a platelet count of 53 x 10^9/L at the time of the first rituximab administration.

Written informed consent was obtained from his parents prior to the treatment.   The same

dose of rituximab was given monthly 4 times, and 80 mg/d CsA was continued.   The

neutrophil count of the patient started to rise 50 days after the first rituximab administration

and then continued to rise thereafter.   Twenty months after the first rituximab therapy his

neutrophil was more than 5.0 x 10^9/L, the Hb level 11 g/dL, and the platelet count 158 x 10^9/L

(Fig. 2).   A BM biopsy performed at 10 months of the first rituximab therapy showed

myeloid and erythroid hyperplasia with reduced megakaryopoiesis (Fig. 1C), and another BM

biopsy performed at 22 months of the therapy revealed a hypercellularity of all three lineage

of cells (Fig. 1D).   Abs against ssDNA, dsDNA, SS-A, SS-B, Sm, DRS-1 and moesin

became undetectable in August of 2008 (Fig. 2), and the titers of PA-IgG and anti-cardiolipin

Abs were reduced from 142.9 to 71.1 ng/10^7cells and from 39.1 to 17.9 U/mL, respectively.

From January to March in 2008, the patient had fever and inflammatory bowel disease of

unknown etiology.　Severe thrombocytopenia recurred after high-dose IVIG (0.3 g/kg/day)

was administered to treat the bowel disease.　A BM biopsy revealed abundant

megakaryocytes suggestive of thrombocytopenia due to increased platelet destruction

secondary to IVIG therapy (Fig. 2).　Four years after the rituximab therapy, his CBC was

normal, and his AA was in complete remission (CR) as of October of 2010.

Discussion

Immune-mediated suppression or destruction of hematopoietic stem cells is a major

mechanism implicated in the pathophysiology of AA (10-12), where aberrant T-cell responses

to autoantigens lead to excessive production of various cytokines, including interferon-γ

(IFN- γ) and tumor necrosis factor-α (TNF- α) in the BM (13-15).　Immunosuppression with

ATG and/or CsA targeting autoreactive T cells has been successfully applied to resolve such

immune-mediated AA (16-18). Antibody-mediated stem cell insults may also be responsible

for BM failure in some patients with AA, but only one case of adult AA which responded to

rituximab has been reported (19).

Rituximab is thought to induce a remission of autoimmune cytopenias such as ITP,

AIHA and TTP by eliminating circulating CD20$^+$ B cells including B cells capable of

producing autoantibodies. Rituximab has also to have an indirect effect on cellular

immunity (6, 20). The elimination of CD20$^+$ B-cells may indirectly normalize

abnormalities in the cellular immunity of patients with ITP such as T-cell receptor Vβ

skewing, a decrease in both the T-helper cell type 1 (Th1)/Th2 ratio and the Fas ligand

expression on Th1 and Th2 cells, and also the regulatory T cell number (21, 22). Increases

in regulatory T cells have been reported after rituximab treatment of patients with SLE (23,

24).

Recent studies identified several autoantibodies against kinectin (25), postmeiotic

segregation increased 1 (26), DRS-1 (7), moesin (8) and hnRNPk (27) in the sera of patients

with AA.   Among these autoantibodies, Abs against moesin, an intracellular protein that

links the cell membrane and cytoskeleton, is unique in the way that it can enhance the

secretion of TNF-α and INF-γ from PBMCs of AA patients through the activation of the

ERK1/2 pathway which is provoked by direct binding to moesin on the cells (28, 29).   This

suggests that the elimination of such functional autoantibodies by rituximab therapy may

restore hematopoiesis in AA patients by way of abolishing the excessive secretion of TNF-α

and IFN-γ.

Some AA patients who failed to respond to ATG/CsA within 6 months of the therapy,

conversely showed a late response and thereby eventually achieved transfusion-independence

(18).   It therefore cannot be denied that the CR obtained after rituximab therapy was induced

by ATG/CsA.   However, our patient did not show any signs of hematologic improvement,

such as an increase in the platelet or reticulocytes counts at the time of the rituximab

administration, which was day 168 of the ATG therapy.   His neutrophil, reticulocyte and

platelet count began to increase on day 50, day 158 and day 309 of the first rituximab therapy,

respectively.   Given the fact that it takes several weeks until the titer of pathogenic

autoantibodies sufficiently decreases after rituximab administration, it seems more reasonable

to ascribe the hematologic recovery to the effect of rituximab than to the late effect of ATG.

The disappearance of AA-associated autoantibodies including anti-DRS-1 Abs and

anti-moesin Abs after rituximab supports the role of rituximab in the restoration of the

patient's marrow failure.

In conclusion, we herein presented the first case where rituximab was successfully

used as an alternative treatment for a pediatric patient with severe AA who was refractory to

standard ATG/CsA therapy.   The presence of autoantibodies such as anti-DRS-1 Abs and

anti-moesin Abs may be useful for predicting response to rituximab therapy in AA patients.

The results of this case warrant a clinical trial using rituximab for the treatment of patients

with AA refractory to ATG.

Acknowledgements

Conflict of interest

The authors declare no conflict of interest.

Figure legends

Figure 1.   Changes in the bone marrow cellularity associated with rituximab.   A, before

therapy; B, 2 months after ATG/CsA therapy; C, 10 months after the first rituximab therapy;

D, 22 months after the first rituximab therapy.

Figure 2.   Clinical course after immunosuppressive therapy.   PC: platelet concentrate, PSL:

prednisolone, +: positive, -: negative.   The black solid line and gray solid line indicate

hemoglobin and the absolute neutrophil count, respectively.   The dotted line indicates the

platelet count.

References

1.   Zecca M, Nobili B, Ramenghi U, Perrotta S, Amendola G, Rosito P, Jankovic M, Pierani P,
De Stefano P, Bonora MR, Locatelli F. Rituximab for the treatment of refractory autoimmune
hemolytic anemia in children. Blood 2003;101:3857-3861.

2.   Arnold DM, Dentali F, Crowther MA, Meyer RM, Cook RJ, Sigouin C, Fraser GA, Lim W,
Kelton JG. Systematic review: efficacy and safety of rituximab for adults with idiopathic

thrombocytopenic purpura. Ann Intern Med 2007;146:25-33.

3.   Scully M, Cohen H, Cavenagh J, Benjamin S, Starke R, Killick S, Mackie I, Machin SJ.
Remission in acute refractory and relapsing thrombotic thrombocytopenic purpura following
rituximab is associated with a reduction in IgG antibodies to ADAMTS-13. Br J Haematol
2007;136:451-461.

4.   Godeau B, Porcher R, Fain O, Lefrere F, Fenaux P, Cheze S, Vekhoff A, Chauveheid MP,
Stirnemann J, Galicier L, Bourgeois E, Haiat S, Varet B, Leporrier M, Papo T, Khellaf M, Michel
M, Bierling P. Rituximab efficacy and safety in adult splenectomy candidates with chronic immune
thrombocytopenic purpura: results of a prospective multicenter phase 2 study. Blood
2008;112:999-1004.

5.   Michel M, Chanet V, Dechartres A, Morin AS, Piette JC, Cirasino L, Emilia G, Zaja F,
Ruggeri M, Andres E, Bierling P, Godeau B, Rodeghiero F. The spectrum of Evans syndrome in
adults: new insight into the disease based on the analysis of 68 cases. Blood 2009;114:3167-3172.

6.   Stasi R. Rituximab in autoimmune hematologic diseases: not just a matter of B cells.
Semin Hematol;47:170-179.

7.   Feng X, Chuhjo T, Sugimori C, Kotani T, Lu X, Takami A, Takamatsu H, Yamazaki H,
Nakao S. Diazepam-binding inhibitor-related protein 1: a candidate autoantigen in acquired
aplastic anemia patients harboring a minor population of paroxysmal nocturnal
hemoglobinuria-type cells. Blood 2004;104:2425-2431.

8.   Takamatsu H, Feng X, Chuhjo T, Lu X, Sugimori C, Okawa K, Yamamoto M, Iseki S,
Nakao S. Specific antibodies to moesin, a membrane-cytoskeleton linker protein, are frequently
detected in patients with acquired aplastic anemia. Blood 2007;109:2514-2520.

9.   Kojima S, Hibi S, Kosaka Y, Yamamoto M, Tsuchida M, Mugishima H, Sugita K, Yabe H,
Ohara A, Tsukimoto I. Immunosuppressive therapy using antithymocyte globulin, cyclosporine,
and danazol with or without human granulocyte colony-stimulating factor in children with
acquired aplastic anemia. Blood 2000;96:2049-2054.

10.   Viale M, Merli A, Bacigalupo A. Analysis at the clonal level of T-cell phenotype and

functions in severe aplastic anemia patients. Blood 1991;78:1268-1274.

11.   Zoumbos NC, Gascon P, Djeu JY, Trost SR, Young NS. Circulating activated suppressor T lymphocytes in aplastic anemia. N Engl J Med 1985;312:257-265.

12.   Herrmann F, Griffin JD, Meuer SG, Meyer zum Buschenfelde KH. Establishment of an interleukin 2-dependent T cell line derived from a patient with severe aplastic anemia, which inhibits in vitro hematopoiesis. J Immunol 1986;136:1629-1634.

13.   Young NS. Hematopoietic cell destruction by immune mechanisms in acquired aplastic anemia. Semin Hematol 2000;37:3-14.

14.   Hara T, Ando K, Tsurumi H, Moriwaki H. Excessive production of tumor necrosis factor-alpha by bone marrow T lymphocytes is essential in causing bone marrow failure in patients with aplastic anemia. Eur J Haematol 2004;73:10-16.

15.   Dubey S, Shukla P, Nityanand S. Expression of interferon-gamma and tumor necrosis factor-alpha in bone marrow T cells and their levels in bone marrow plasma in patients with aplastic anemia. Ann Hematol 2005;84:572-577.

16.   Bacigalupo A, Broccia G, Corda G, Arcese W, Carotenuto M, Gallamini A, Locatelli F, Mori PG, Saracco P, Todeschini G, et al. Antilymphocyte globulin, cyclosporin, and granulocyte colony-stimulating factor in patients with acquired severe aplastic anemia (SAA): a pilot study of the EBMT SAA Working Party. Blood 1995;85:1348-1353.

17.   Rosenfeld SJ, Kimball J, Vining D, Young NS. Intensive immunosuppression with antithymocyte globulin and cyclosporine as treatment for severe acquired aplastic anemia. Blood 1995;85:3058-3065.

18.   Frickhofen N, Heimpel H, Kaltwasser JP, Schrezenmeier H. Antithymocyte globulin with or without cyclosporin A: 11-year follow-up of a randomized trial comparing treatments of aplastic anemia. Blood 2003;101:1236-1242.

19.   Hansen PB, Lauritzen AM. Aplastic anemia successfully treated with rituximab. Am J Hematol 2005;80:292-294.

20.   Cooper N, Arnold DM. The effect of rituximab on humoral and cell mediated immunity

and infection in the treatment of autoimmune diseases. Br J Haematol;149:3-13.

21.   Stasi R, Del Poeta G, Stipa E, Evangelista ML, Trawinska MM, Cooper N, Amadori S. Response to B-cell depleting therapy with rituximab reverts the abnormalities of T-cell subsets in patients with idiopathic thrombocytopenic purpura. Blood 2007;110:2924-2930.

22.   Stasi R, Cooper N, Del Poeta G, Stipa E, Laura Evangelista M, Abruzzese E, Amadori S. Analysis of regulatory T-cell changes in patients with idiopathic thrombocytopenic purpura receiving B cell-depleting therapy with rituximab. Blood 2008;112:1147-1150.

23.   Sfikakis PP, Souliotis VL, Fragiadaki KG, Moutsopoulos HM, Boletis JN, Theofilopoulos AN. Increased expression of the FoxP3 functional marker of regulatory T cells following B cell depletion with rituximab in patients with lupus nephritis. Clin Immunol 2007;123:66-73.

24.   Vallerskog T, Gunnarsson I, Widhe M, Risselada A, Klareskog L, van Vollenhoven R, Malmstrom V, Trollmo C. Treatment with rituximab affects both the cellular and the humoral arm of the immune system in patients with SLE. Clin Immunol 2007;122:62-74.

25.   Hirano N, Butler MO, Von Bergwelt-Baildon MS, Maecker B, Schultze JL, O'Connor KC, Schur PH, Kojima S, Guinan EC, Nadler LM. Autoantibodies frequently detected in patients with aplastic anemia. Blood 2003;102:4567-4575.

26.   Hirano N, Butler MO, Guinan EC, Nadler LM, Kojima S. Presence of anti-kinectin and anti-PMS1 antibodies in Japanese aplastic anaemia patients. Br J Haematol 2005;128:221-223.

27.   Qi Z, Takamatsu H, Espinoza JL, Lu X, Sugimori N, Yamazaki H, Okawa K, Nakao S. Autoantibodies specific to hnRNP K: a new diagnostic marker for immune pathophysiology in aplastic anemia. Ann Hematol;89:1255-1263.

28.   Espinoza JL, Takamatsu H, Lu X, Qi Z, Nakao S. Anti-moesin antibodies derived from patients with aplastic anemia stimulate monocytic cells to secrete TNF-alpha through an ERK1/2-dependent pathway. Int Immunol 2009;21:913-923.

29.   Takamatsu H, Espinoza JL, Lu X, Qi Z, Okawa K, Nakao S. Anti-moesin antibodies in the serum of patients with aplastic anemia stimulate peripheral blood mononuclear cells to secrete TNF-alpha and IFN-gamma. J Immunol 2009;182:703-710.
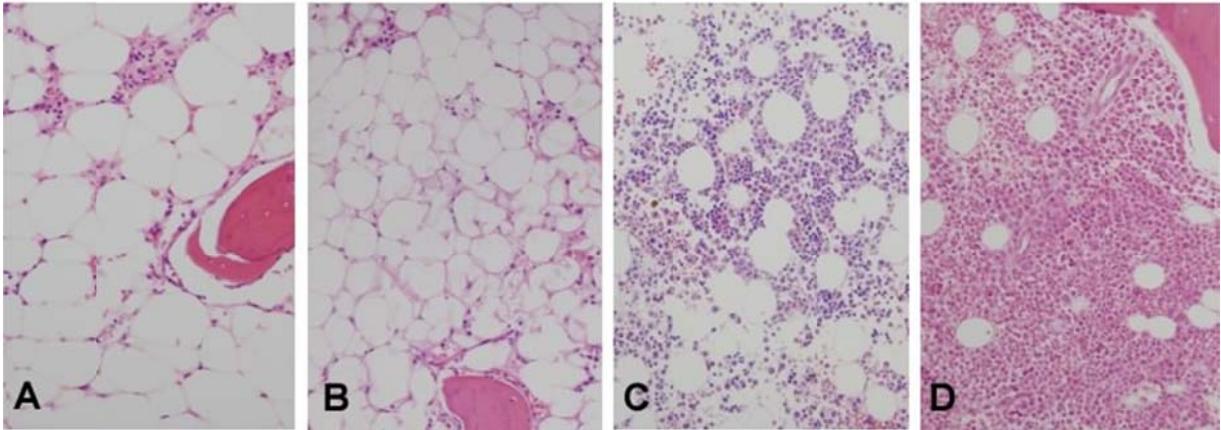
Figure 1

Figure 2