Perfusable Tissue Index Obtained by Positron Emission Tomography as a Marker of Myocardial Viability in Patients With Ischemic Ventricular Dysfunction

Hideki Itoh, MD; Masanobu Namura, MD; Hiroyuki Seki, MD*;
Toru Asai, MD**; Taketsugu Tsuchiya, MD; Hiroaki Uenishi, MD;
Hiroyuki Fujii, MD; Shinichirou Fujita, MD; Yujirou Tanabe, MD;
Jun Ito, MD; Masami Shimizu, MD[†]; Hiroshi Mabuchi, MD[†]

In areas of severe asynergy, the clinically important task is to identify functionally recoverable myocardium. Fourteen patients with asynergy were investigated by H₂¹⁵O dynamic positron emission tomography imaging before revascularization. Regional myocardial blood flow (MBF) was determined and the water-perfusable tissue fraction (PTF) for each region of interest and the total anatomical tissue fraction (ATF) were estimated. The PTF/ATF was analyzed as the water perfusable tissue index (PTI). Asynergy was defined as segments with wall motion more than 2 SD below than that of a normal population. An increase of >0.8 SD in anterior wall segments with asynergy and an increase of >0.6 SD in inferior wall asynergy were defined as significant improvements of wall motion indicative of viable myocardium. Fifteen segments with wall motion abnormalities less than -2 SD and 10 control segments were identified; 7 segments recovered and 8 segments did not. MBF was similar in both groups of segments before revascularization (0.78 ± 0.27 vs 0.73 ± 0.18 ml·min⁻¹·g⁻¹, NS). The PTI in the recovered segments was significantly higher than that in the unimproved segments (0.734 ± 0.058 vs 0.592 ± 0.038 , p<0.0001) and was similar to that of the control segments. After revascularization, the PTI correlated with the SD of wall motion (p<0.05, r=0.58). PTI may be a good predictor of contractile recovery after revascularization. (*Circ J* 2002; **66**: 341–344)

Key Words: Hibernation; Myocardial viability; Perfusable tissue index; Positron emission tomography; Ventricular dysfunction

Ithough many patients with multivessel coronary artery disease and severely depressed left ventricular (LV) function will benefit from revascularization, clinicians may be reluctant to recommend coronary artery bypass graft surgery (CABG) or coronary angioplasty (PTCA) in such patients without evidence of myocardial viability in the regions with severe asynergy. The clinically important tasks are to identify functionally recoverable myocardium and estimate the residual blood flow to these regions.

A number of radionuclide imaging techniques have been developed for detecting viable myocardium and the usefulness of ²⁰¹Tl redistribution, in particular, has been reported,^{1–6} as well as that of positron emission tomography (PET) using ¹³N-ammonia and ¹⁸F-2-fluoro-2-deoxyglucose (¹⁸FDG)? However, the true clinical value of these methods has not been well established and, moreover, these methodologies have inherent disadvantages, such prolonged examination time and/or requiring the use of radionuclides. Viable myocardium may be able to exchange water rapidly compared with necrotic tissue^{8–11} and so we hypothesized that the perfusable tissue index (PTI) would identify viable myocardium and predict improved regional function after revascularization in patients with severe coronary artery disease and depressed LV function.

Methods

Patients

Between February 1998 and April 2000, 14 consecutive patients (11 men, 3 women; age, 60 ± 14 years) with chronic coronary artery disease and LV dysfunction were scheduled for coronary revascularization. The baseline LV ejection fraction was $41\pm13\%$. Six patients had diabetes mellitus. Informed consent was obtained from all 14 patients before enrollment in the study.

The patients were considered eligible for inclusion if they had the following: (1) significant stenosis of the proximal left anterior descending (LAD) coronary artery or right coronary artery (RCA) that was suitable for CABG or PTCA, (2) severe anterior or inferior wall dysfunction on contrast cineventriculography, and (3) complete revascularization of the dysfunctional segments without perioperative or periprocedural myocardial infarction defined as a new onset of Q-wave on the ECG and/or an increase in plasma cardiac enzyme activity after revascularization. The patients were documented to have high-grade stenosis (>75% diameter reduction) of either the proximal LAD or RCA by coronary angiography (CAG) and regional asynergy (severe

⁽Received July 18, 2001; revised manuscript received December 11, 2001; accepted January 11, 2002)

Departments of Cardiology, *Radiology, and **Thoracic and Cardiovascular Surgery, Kanazawa Cardiovascular Hospital and †The Second Department of Internal Medicine, School of Medicine, Kanazawa University, Kanazawa, Japan

Mailing address: Hideki Itoh, MD, The Second Department of Internal Medicine, School of Medicine, Kanazawa University, 13-1 Takaramachi, Kanazawa 920-8640, Japan. E-mail: i-yoko@rj8.so-net.ne.jp

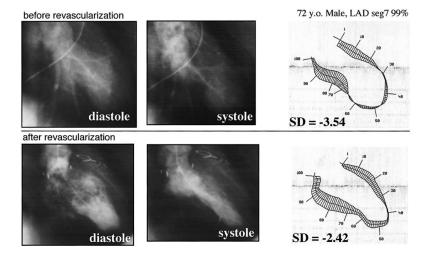

hypokinesis, akinesis or dyskinesis) by left ventriculography (LVG). Patients with atrial fibrillation were excluded. Three patients had 1-vessel disease and 11 had 3-vessel disease. Ten patients underwent CABG and 4 had PTCA.

Cardiac Catheterization and LV Wall Motion Analysis

Initially, selective CAG and biplane LVG were performed in all patients within 1 week of the PET study and then a second round of CAG and LVG was performed 2 months after revascularization. Regional LV wall motion was analyzed and quantified by the centerline method using BILDANALYSE Cardio 500 (Kontron Instruments, Tokyo). Briefly, the left ventriculogram in the right anterior oblique projection was divided into 100 segments¹² Chords 1-9 and 81-100 were excluded from analysis because they reflect movement of the aortic root and mitral valve, respectively. The remaining chords of the LV were divided into 5 regions (anterobasal: chords 10-26; anterolateral: chords 27-43; apical: chords 44-60; inferior: chords 61-70; and posterobasal: chords 71-80). The segments of the LAD were defined as chords 10-43, and those of the RCA were defined as chords 61-80. Regional LV wall motion was expressed as the standard deviation (SD) per chord of a normal control population, and the wall motion abnormality was quantified (Fig 1). Severe asynergy was defined as a segment with an average wall motion 2 or more SD below that of a normal population. An increase of >0.8 SD in anterior wall segments with asynergy and an increase of >0.6 SD in inferior wall asynergy were defined as significant improvements of wall motion indicative of recoverable myocardium.13

Positron Emission Tomography

Dynamic PET was performed with the Headtome IV (SET 1400) PET scanner. Oxygen-15-carbon monoxide was generated by 740–1,110 MBq (20–30 mCi) ¹⁵O-water injected intravenously by an infusion pump as a slow bolus over 120 s. Beginning with tracer injection, serial emission scans were acquired in a decay-compensated mode for 6 min. Regional myocardial blood flow (MBF: $ml \cdot min^{-1} \cdot g^{-1}$) was determined, as well as the water perfusable tissue fraction (PTF) for each region of interest (ROI) (PTF: g of water perfusable tissue (PT) = PT/ml of ROI). The extravascular tissue density gives the total anatomical tissue fraction (ATF), which includes both the water perfusable and nonperfusable tissue (ATF: g of total anatomical tissue = (PT+ non-PT)/ml of ROI). Thus, the ratio of PTF/ATF for a

Fig 1. Regional analysis of left ventricular wall motion in a case of asynergy. In the centerline method, the SD of the LAD region was -3.54 before revascularization. The wall motion of the LAD region improved to -2.42 after revascularization.

given ROI indicates the water perfusable fraction of the total tissue. We defined PTF/ATF as the water perfusable tissue index (PTI: g of PT/g of total tissue = PT + non-PT) $^{8-11}$ and we used the theory that the time – activity curves generated from ROIs placed over the left atrial chamber and LV myocardium fitted a single tissue compartment model.^{11,14}

Statistical Analysis

All data are expressed as the means \pm SD. The 3 groups were analyzed using a one-way analysis of variance (ANOVA). When statistically significant differences were noted, group comparisons were performed using Scheffe's method. Categorical data were compared by chi-square analysis. Correlations were assessed by linear regression analysis and Pearson's correlation coefficient. Differences were considered statistically significant when p<0.05.

Results

Changes in LV Wall Motion on Follow-up

At baseline (as determined by LVG before revascularization), 18 segments revealed wall motion abnormalities 2 SD below normal and 10 did not. Three segments with severe asynergy did not undergo revascularization, so were excluded from analysis, leaving 15 segments to be analyzed in this study (Table 1). At follow-up, 7 of the 15 segments with severe asynergy had recovered $(-3.30\pm0.84 \text{ to } -1.75\pm$ 0.63 SD) and 8 segments had not $(-3.17\pm0.57 \text{ to } -3.13\pm0.44$ SD). There was no difference in the SD of LV wall motion between the improved and unimproved segments at baseline $(-3.30\pm0.84 \text{ vs } -3.17\pm0.57 \text{ SD})$. The proportion of patients with Q waves in the asynergic regions was not significantly different between the 2 groups (4/7 vs 3/8, NS) (Table 1).

PET Findings

The MBF estimated by ¹⁵O-water in both the improved and unimproved segments was significantly lower than that in the remote segments (remote segments: 1.13 ± 0.32 , improved segments: 0.78 ± 0.27 , unimproved segments: $0.73\pm$ $0.18 \text{ ml} \cdot \text{min}^{-1} \cdot \text{g}^{-1}$, respectively; Fig 2). However, there was also no difference in this index between the improved and unimproved segments. In contrast, the PTI of the improved segments did not differ from that of the remote segments, and was significantly higher than that of the unimproved segments (remote segments: 0.740 ± 0.043 , improved seg-

Table 1 Clinical, Wall Motion and PET Analysis Data

Segment no.	Site	Stenosis (%)	Q wave	pre SD	post SD	$\frac{MBF}{(g \cdot ml^{-1} \cdot min^{-1})}$	ATF (g/min)	PTF (g/min)	PTI
Improved									
1	LAD	75	+	-3.54	-2.42	0.70	0.642	0.474	0.738
2	RCA	75	+	-2.02	-0.64	1.07	0.577	0.427	0.740
3	LAD	99	+	-3.99	-2.10	0.72	0.708	0.597	0.843
4	LAD	95	_	-3.14	-2.14	0.48	0.764	0.544	0.712
5	RCA	100	_	-2.84	-1.78	0.83	0.766	0.514	0.671
6	RCA	95	+	-4.66	-2.01	0.45	0.612	0.466	0.761
7	RCA	95	_	-2.61	0.39	1.19	0.481	0.324	0.674
Mean		90		-3.30	-1.75	0.78	0.650	0.478	0.734
SD		10		0.84	0.63	0.27	0.104	0.088	0.058
Unimproved									
1 [°]	LAD	95	_	-3.48	-3.58	0.98	0.762	0.453	0.594
2	LAD	100	+	-3.11	-3.50	0.72	0.778	0.480	0.617
3	RCA	100	+	-3.36	-2.77	0.48	0.638	0.417	0.654
4	LAD	75	_	-2.08	-2.33	0.57	0.787	0.496	0.630
5	LAD	75	_	-3.17	-2.97	0.94	0.743	0.413	0.556
6	RCA	90	_	-3.23	-2.85	0.61	0.709	0.393	0.554
7	LAD	90	+	-3.34	-3.20	0.67	0.533	0.311	0.583
8	LAD	99	_	-4.18	-3.72	0.85	0.693	0.383	0.553
Mean		91		-3.17	-3.13	0.73	0.705	0.418	0.592
SD		10		0.57	0.44	0.18	0.085	0.059	0.038
Remote									
1	RCA	50	_	0.82	-0.82	0.58	0.682	0.565	0.828
2	RCA	90	_	0.12	1.65	1.31	0.550	0.411	0.747
3	LAD	0	_	-0.42	-0.42	1.50	0.580	0.407	0.702
4	RCA	75	_	-1.23	4.27	1.29	0.554	0.437	0.789
5	LAD	75	_	2.97	0.57	1.14	0.710	0.493	0.694
6	RCA	95	_	1.30	0.61	0.75	0.686	0.514	0.749
7	RCA	0	_	-0.14	-0.09	0.93	0.648	0.460	0.710
8	LAD	90	_	-1.40	-0.62	1.56	0.633	0.447	0.706
9	RCA	0	_	-1.61	-0.43	1.19	0.592	0.445	0.752
10	RCA	90	_	-1.83	-1.00	0.55	0.781	0.561	0.718
Mean		47		0.04	0.52	1.13	0.642	0.474	0.740
SD		42		1.47	1.60	0.32	0.075	0.057	0.043

RCA, right coronary artery; LAD, left anterior descending coronary artery; pre SD, standard deviation of regional wall motion before revascularization; post SD, standard deviation of regional wall motion after revascularization; MBF, myocardial blood flow; ATF, anatomical tissue fraction; PTF, perfusable tissue fraction; PTI, perfusable tissue index.

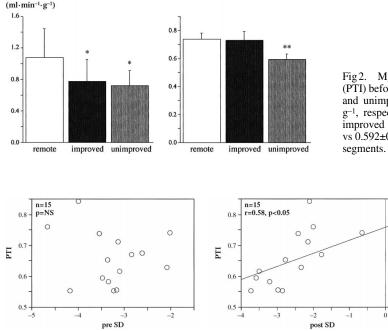

PTI

Fig 2. Myocardial blood flow (MBF) and perfusable tissue index (PTI) before revascularization. MBF was similar in both the improved and unimproved segments (0.780 ± 0.276 vs 0.731 ± 0.180 ml·min⁻¹·g⁻¹, respectively). In contrast, PTI was significantly higher in the improved segments than in the unimproved segments (0.734 ± 0.058 vs 0.592 ± 0.038 , respectively), and was similar to the control (remote) segments. *p<0.05 vs remote, **p<0.0001 vs remote and improved.

Fig 3. Correlation between LV wall motion and perfusable tissue index (PTI). In the segments with severe LV dysfunction, the PTIs significantly correlated with the SD of LV wall motion after revascularization, but not before revascularization.

Circulation Journal Vol. 66, April 2002

MBF

ments: 0.734±0.058, unimproved segments: 0.592±0.038, respectively). In the 15 segments with severe LV dysfunction, the PTI significantly correlated with the SD of LV wall motion after revascularization but not before (Fig 3).

Discussion

Because many patients with multivessel coronary artery disease and severe LV dysfunction will benefit from revascularization, it is very important to precisely identify recoverable myocardium and a number of radionuclide imaging techniques have been developed for this purpose. Schwaiger et al¹⁶ and Tillisch et al¹⁷ identified viable myocardium by demonstrating sustained glucose utilization in hypoperfused asynergic segments using ¹³N-ammonia and ¹⁸FDG to qualitatively assess MBF and residual tissue metabolism, respectively. However, the uptake of ¹⁸FDG is influenced by the patient's metabolic state, which can be affected by diseases such as diabetes mellitus and by plasma glucose levels.

In the present study, we demonstrated that the PTI can identify viable myocardium and predict improvement in regional function after revascularization in patients with depressed LV function. This method is based on the hypothesis that only viable myocardium exchanges water rapidly, so, in theory, the PTI should differentiate hibernating myocytes from necrotic ones in regions of myocardial infarction? Iida et al reported that the absolute mass and proportion of histochemically defined noninfarcted tissue could be quantitated with PTF and PTI in the canine heart with an old myocardial infarction.¹⁸ In our study, the PTI correlated with wall motion after revascularization, but not before. Although the relationship between the degree of myocardial necrosis and subsequent improvement of myocardial contractility after revascularization can be guessed, the precise details of this relationship should be obvious. de Silva et al reported that contractile recovery occurred only in segments where the PTI was ≥ 0.7 , and there was good agreement between the PTI and FDG methods for predicting improvements in regional wall motion after revascularization¹⁰ Our results agree with that previous report.

Dobutamine echocardiography is the predominant imaging method used to assess viable but dysfunctional myocardium to predict early improvement in regional LV function after PTCA^{19,20} and future studies need to compare PTI and dobutamine echocardiography as the most useful predictor of viable myocardium.

Study Limitations

First, only a small number of patients with severe ischemic LV dysfunction were evaluated. Second, the follow-up period was short, and long-term follow-up is required. Third, the study group included many patients with 3-vessel disease. Therefore, the differences in the evaluations of the control and unimproved segments to those of de Silva et al might reflect the differences in the patients' characteristics (de Silva and present study: 0.97 and 0.74, 0.45 and 0.59, respectively).

Acknowledgments

This work was presented in part at the 65th Annual scientific Meeting of the Japanese Circulation Society, Kyoto, March 2001.

References

1. Bonow RO. Identification of viable myocardium. Circulation 1996;

94: 2674–2680.

- Ragosta M, Beller GA, Watson DD, Kaul S, Gimple LW. Quantitative planar rest-redistribution ²⁰¹Tl imaging in detection of myocardial viability and prediction of improvement in left ventricular function after coronary bypass surgery in patients with severely depressed left ventricular function. *Circulation* 1993; **87**: 1630–1641.
- Bax JJ, Wijns W, Cornel JH, Visser FC, Boersma E, Fioretti PM. Accuracy of currently available techniques for prediction of functional recovery after revascularization in patients with left ventricular dysfunction due to chronic coronary artery disease: Comparision of pooled data. J Am Coll Cardiol 1997; 30: 1451–1460.
- Faraggi M, Karila-Cohen D, Brochet E, Lebtahi R, Czitrom D, Feldman LJ, et al. Relationship between resting ²⁰¹Tl reserve redistribution, microvascular perfusion, and functional recovery in acute myocardial infarction. *J Nucl Med* 2000; **42:** 393–399.
- Chikamori T, Hirose K, Hamada T, Hitomi N, Kitaoka H, Yabe T, et al. Functional recovery after coronary artery bypass grafting in patients with severe left ventricular dysfunction and preserved myocardial viability in the left anterior descending arterial territory as assessed by thallium-201 myocardial perfusion imaging. *Jpn Circ J* 1999; 63: 752–758.
- Fujino S, Matsunari I, Saga T, Okazaki H, Haraki T, Aoyama T, et al. Residual cardiomyocytes and scintigraphic findings in advanced coronary artery disease: Correlation with technetium-99m-tetrofosmin and thallium-201 single photon emission computed tomography. *Jpn Circ J* 1999; 63: 64–67.
- Schelbert HR. The usefulness of positron emission tomography. Curr Probl Cardiol 1998; 23: 69–120.
- Gerber BL, Melin JA, Bol A, Labar D, Cogneau M, Michel C, et al. Nitrogen-13-ammonia and oxygen-15-water estimates of absolute myocardial perfusion in left ventricular ischemic dysfunction. *J Nucl Med* 1998; **39**: 1655–1662.
- Yamamoto Y, de Silva R, Rhodes CG, Araujo LI, Iida H, Rechavia E, et al. A new strategy for the assessment of viable myocardium and regional myocardial blood flow using ¹⁵O-water and dynamic PET. *Circulation* 1992; 86: 167–178.
- de Silva R, Yamamoto Y, Rhodes CG, Iida H, Nihoyannopoulos P, Davies GJ, et al. Preoperative prediction of the outcome of coronary revascularization using positron emission tomography. *Circulation* 1992; 86: 1738–1742.
- Iida H, Rhodes CG, de Silva R, Yamamoto Y, Araujo LI, Maseri A, et al. Myocardial tissue fraction: Correction for partial volume effects and measure of tissue viability. J Nucl Med 1991; 32: 2169–2175.
- Sheehan FH, Bolson EL, Dodge HT, Mathey DG, Schofer J, Woo HW, et al. Advantages and applications of the centerline method for characterizing regional ventricular function. *Circulation* 1986; 74: 293–305.
- Sheehan FH, Mathey DG, Schofer J, Dodge HT, Bolson EL. Effect of interventions in salvaging left ventricular function in acute myocardial infarction: A study of intracoronary streptokinase. *Am J Cardiol* 1983; 52: 431–438.
- Iida H, Kanno I, Takahashi A, Miura S, Murakami M, Takahashi K, et al. Measurement of absolute myocardial blood flow with H2¹⁵O and dynamic positron emission tomography. *Circulation* 1988; **78**: 104–115.
- Bonow RO, Dilsizian V, Cuocolo A, Bacharach SL. Identification of viable myocardium in patients with chronic coronary artery disease and left ventricular dysfunction: Comparision of thallium scintigraphy with reinjection and PET imaging with ¹⁸F-fluorodeoxyglucose. *Circulation* 1991; 83: 26–37.
- Schwaiger M, Brunken R, Grover-Mckay M, Krivokapich J, Child J, Tillisch JH, et al. Regional myocardial metabolism in patients with acute myocardial infarction assessed by positron emission tomography. *J Am Coll Cardiol* 1986; **8**: 800–808.
 Tillisch J, Brunken R, Schwaiger M, Schwaiger M, Mandelkern M,
- Tillisch J, Brunken R, Schwaiger M, Schwaiger M, Mandelkern M, Phelps M, et al. Reversal of cardial wall motion abnormalities predicted by using positron emission tomography. *N Engl J Med* 1986; **314:** 884–888.
- Iida H, Tamura Y, Kitamura K, Bloomfield P, Eberl S, Ono Y. Histochemical correlates of ¹⁵O-water-perfusable tissue fraction in experimental canine studies of old myocardial infarction. *J Nucl Med* 2000; **41:** 1737–1745.
- Saito I, Watanabe S, Masuda Y. Detection of viable myocardium by dobutamine stress tagging magnetic resonance imaging with threedimensional analysis by automatic trace method. *Jpn Circ J* 2000; 64: 487–494.
- Haque T, Furukawa T, Takahashi M, Maeda K, Kinoshita M. Myocardial viability detected by dobutamine echocardiography in patients with chronic coronary artery disease, and long-term outcome after coronary angioplasty. *Jpn Circ J* 2000; 64: 183–190.