Sixteen-Slice Computed Tomography, Transthoracic Real-Time 3-Dimensional Echocardiography and Magnetic Resonance Imaging Assessment of a Long-Term Survivor of Rupture of Sinus of Valsalva Aneurysm

Key words: Valsalva, aneurysm, rupture, magnetic resonance imaging (MRI), multislice computed tomography, echocardiography

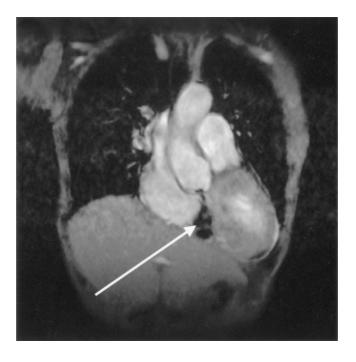

Figure 1. Cine MRI image. An abnormal flow drained from aorta into the RA is seen (arrow).

A 71-year-old woman was referred to our hospital because of abdominal pain and diarrhea. Immediately after a diagnosis of acute enterocolitis had been made, the medical treatment began. On admission, the chest radiograph showed cardiomegaly (cardio-thoracic ratio; CTR =67%), and she had a systolic cardiac murmur. She had been diagnosed with a heart murmur 25 years previously but had not had further examinations. Although she had been encouraged to undergo surgery since then, she had not had any symptoms and had never consulted a physician until this occasion. Transthoracic and transesophageal echocardiography (2-dimensional) confirmed the diagnosis of a ruptured aneurysm of the right sinus of Valsalva into the right atrium (RA). Abnormal flow drained from aorta into the RA was shown by a cine magnetic resonance imaging (Cine MRI) (Fig. 1). The contrast-enhanced scan with multislice computed tomography (MSCT) performed using a 16-slice scanner revealed a long tubular structure (10 mm long and 5 mm in diameter) which protruded from the right sinus of Valsalva into the RA (Fig. 2). Transthoracic real-time 3-dimensional echocardiography (RT3DE) (Sonos 7500, Philips Medical Systems) was also performed (Fig. 3). She rejected to cardiac catheterization and/or operation. Cardiomegaly improved

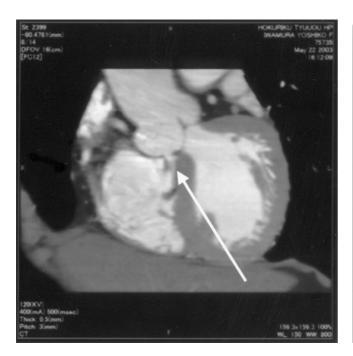

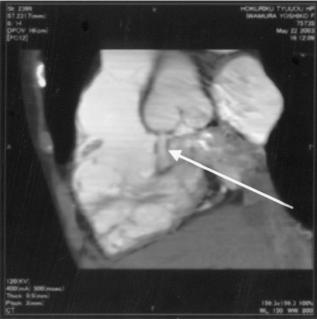

Figure 2. MSCT images. A long tubular structure from the right sinus of Valsalva protruding into the RA is clearly demonstrated (arrows).

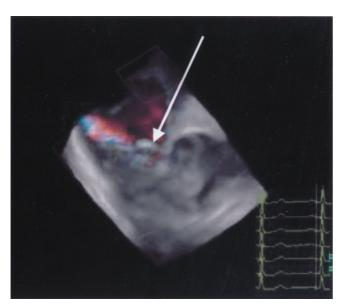

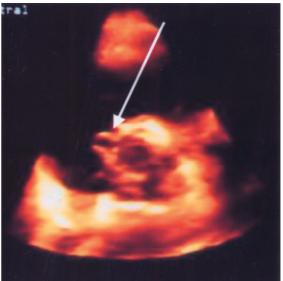

Figure 3. Transthoracic RT3DE images. An aorta-to-right atrial fistula through a ruptured right coronary sinus of Valsalva is seen (arrows).

(CTR =55%) after a 2-month treatment with diuretics (furosemide and spironolactone). At 2-year follow-up, the patient remained asymptomatic and in New York Heart Association functional class I without operative intervention.

Rupture of sinus of Valsalva aneurysms occurs infrequently. The incidence is between 0.14% and 0.96% in patients undergoing open heart surgical procedures (1–3). A mean survival period of 3.9 years has been reported in patients with untreated ruptured sinus of Valsalva aneurysms (4). This patient survived for at least 25 years without surgery. Thus, we consider this is to be an extremely rare case. To our knowledge, this is the first reported case with 3D echocardiographic

findings of ruptured sinus of Valsalva aneurysm.

References

- 1) Mayer JH 3rd, Holder TM, Canent RV. Isolated nonruptured sinus of Valsalva aneurysm: serendipitous detection and correction. J Thorac Cardiovasc Surg 69: 429–432, 1975.
- 2) Heydorn WH, Nelson WP, Fitterer JD, Floyd GD, Strevey TE. Congenital aneurysm of the sinus of Valsalva protruding into the left ventricle: review of diagnostic and treatment of the nonruptured aneurysm. J Thorac Cardiovasc Surg 71: 839–845, 1976.
- 3) Chu SH, Hung CR, How SS, et al. Ruptured aneurysms of the sinus of Valsalva in Oriental patients. J Thorac Cardiovasc Surg 99: 288–298, 1990.
- 4) Adams JE, Sawyers JL, Scott HW Jr. Surgical treatment for aneurysms of the aortic sinuses with aorticoatrial fistula: experimental and clinical study. Surgery 41: 26–42, 1957.

Yoshihiro NOJI*,****, Senshu HIFUMI*, Toshirou NAGAYOSHI**, Shinya NAGASAWA*,****, Tetsuya KASUGA*, Kenji MIWA*,****, Tsutomu KOBAYASHI*** and Hiroshi MABUCHI****

From *the Department of Internal Medicine, and **the Department of Radiplogy, and ***the Department of Anesthesiology,

Hokuriku Central Hospital, Oyabe, and ****the Molecular Genetics of Cardiovascular Disorders,

Division of Cardiovascular Medicine, Graduate School of Medical Science, Kanazawa University, Kanazawa

Received for publication September 24, 2004; Accepted for publication December 14, 2004

Reprint requests should be addressed to Dr. Yoshihiro Noji, Molecular Genetics of Cardiovascular Disorders, Division of Cardiovascular Medicine,

Graduate School of Medical Science, Kanazawa University, 13-1 Takara-machi, Kanazawa 920-8641