Physical therapy for a patient with neuromyelitis optica during the acute phase: A case report

メタデータ	言語: jpn
	出版者:
	公開日: 2021-05-20
	キーワード (Ja):
	キーワード (En):
	作成者:
	メールアドレス:
	所属:
URL	https://doi.org/10.24517/00061935
	This work is licensed under a Creative Commons

This work is licensed under a Creative Commons Attribution-NonCommercial-ShareAlike 3.0 International License.



# Physical therapy for a patient with neuromyelitis optica during the acute phase: A case report

SAGE Open Medical Case Reports Volume 9: 1–5 © The Author(s) 2021 Article reuse guidelines: sagepub.com/journals-permissions DOI: 10.1177/2050313X211013679 journals.sagepub.com/home/sco



# Yuichi Nishikawa<sup>1,2</sup>, Noriaki Maeda<sup>3</sup> and Hiroaki Kimura<sup>4</sup>

### Abstract

The aim of this report was to examine the safety of physical therapy for hemiplegia in a patient with neuromyelitis optica in the acute phase. A 32-year-old female with neuromyelitis optica diagnosed by magnetic resonance imaging had a T2-weighted hyperintense lesion in the central cord from C2 to T2 and was positive for serum anti-aquaporin-4 antibodies. Upon admission to the hospital, her Expanded Disability Status Scale, Medical Research Council scale for muscle strength score, and sensory score (according to the American Spinal Injury Association sensory assessment) were 9.0, 37, and 158, respectively. The patient commenced physical therapy on day 4. A locomotion exercise using an orthosis was started as soon as possible. Her left-side limb muscle strength improved to approximately grade 4 by a manual muscle test with improvements in the Expanded Disability Status Scale score (from 9.0 to 6.0), Medical Research Council scale for muscle strength score (from 37 to 54), sensory score (from 152 to 203), and all functional independence measure dominants compared with the respective values on admission. This report shows that a carefully supervised physical therapy program did not cause deterioration of the patient's symptoms.

### **Keywords**

Neuromyelitis optica, physical therapy, acute phase

Date received: 28 September 2020; accepted: 8 April 2021

# Introduction

Neuromyelitis optica (NMO) is an inflammatory disorders characterized by repeated exacerbation and remission of severe optic neuritis and transverse myelitis.<sup>1</sup> Transverse myelitis often leads to a flaccid paralysis along the area of inflammation. Physical therapy is one treatment for NMO. However, there are only few reports regarding physical therapy for NMO,<sup>2,3</sup> and no published studies have focused on the safety of physical therapy during the acute phase. This article reports an instance of acute phase physical therapy in a patient with NMO.

# Case

The patient was a 32-year-old female with NMO diagnosed by magnetic resonance imaging (MRI) who had a T2-weighted hyperintense lesion in the central cord from C2 to T2 (Figure 1) and was positive for serum anti-aquaporin-4 antibodies. Written informed consent was obtained from the patient for her anonymized data to be published in this article. The patient visited our hospital because of left hemiplegia and limb sensory disorder. Upon admission to the hospital, her Expanded Disability Status Scale (EDSS) score,<sup>4</sup> Medical Research Council (MRC) score for muscle strength score,<sup>5</sup> and sensory score (according with American Spinal Injury Association sensory

 <sup>1</sup>Division of Rehabilitation, Department of Clinical Practice and Support, Hiroshima University Hospital, Hiroshima, Japan
 <sup>2</sup>Faculty of Frontier Engineering, Institute of Science & Engineering, Kanazawa University, Kanazawa, Japan
 <sup>3</sup>Division of Sports Rehabilitation, Graduate School of Biomedical and Health Sciences, Hiroshima University, Hiroshima, Japan
 <sup>4</sup>Department of Rehabilitation Medicine, Hiroshima University Hospital, Hiroshima, Japan

## Corresponding Author:

Yuichi Nishikawa, Faculty of Frontier Engineering, Institute of Science & Engineering, Kanazawa University, Kakuma-machi, Kanazawa 920-1192, Ishikawa, Japan.

Email: yuichi@se.kanazawa-u.ac.jp

Creative Commons Non Commercial CC BY-NC: This article is distributed under the terms of the Creative Commons Attribution-NonCommercial 4.0 License (https://creativecommons.org/licenses/by-nc/4.0/) which permits non-commercial use, reproduction and distribution of the work without further permission provided the original work is attributed as specified on the SAGE and Open Access pages (https://us.sagepub.com/en-us/nam/open-access-at-sage).

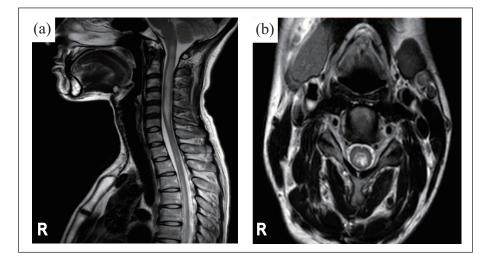

Figure I. Spinal cord MRI in the acute phase. The sagittal plane (a) and axial plane (b) of T2-weight hyperintense lesion in the central cord.

assessment)<sup>6</sup> were 9.0, 37, and 158, respectively. She had paralysis and decrease muscle tone in the left side of her body (mainly in the lower limb, L1-S5 region), but no respiratory and pain problem. The clinical chart of the medical treatment, rehabilitation program, and clinical improvement is shown in Figure 2. The patient underwent treatment by steroid pulse therapy (methylprednisolone 1000 mg/day, days 2–4, and days 6–8). In addition, plasma exchange (plasma volume = 60 mL/kg/day, days 10, 13, 16, 18, and 20) was performed five sessions and intravenous immunoglobulin (dosage = 0.4 g/kg/day, days 24, 25, 26, 27, and 28) was administered five times (Figure 2(a)). Prednisolone was taken orally 20 mg/day as posttherapy. The patient commenced physical therapy on day 4. During the first physical therapy evaluation, her general status was lucid and her left-side limb muscle strength (i.e. paralysis side) was approximately grade 1-2 by a manual muscle test (MMT). She started a standing exercise and muscle strength training immediately. Physical therapy was performed 5 days/week for 60 min. The muscle strength training started with isotonic movements (shoulder flexion, hip flexion, and knee extension). The paralyzed muscles received electrical muscle stimulation (EMS) using an EMS device (AUTO Tens PRO Rehabili Unit; Homer Ion Co. Ltd., Tokyo, Japan). We performed EMS at 20 Hz with a monophasic square-wave pulse with a duration of 250 µs, an on time of 5 s, an off time of 2 s, no rise time, and decay using the EMS device. Belt electrodes were used for skeletal muscle stimulation. The electrodes were wrapped around the waist, distal parts of the thigh, and the crus of the paralyzed side (Figure 3). Each exercise was performed without exceeding 17 on the 15-point Borg scale. Furthermore, she was carried out gait practice step by step as the spasticity improved. She performed a locomotion exercise using a walker and knee-ankle-foot orthosis from day 14. She also started locomotion using an elbow crutch and foot orthosis without assistance from day 24. She was subsequently transferred to a rehabilitation hospital on day 34 because her overall condition had improved and she had completed treatment in the acute phase. Her left-side limb muscle strength improved to approximately grade 4 by the MMT, with improvements in the EDSS score (from 9.0 to 6.0), MRC muscle strength score (from 37 to 54), sensory score (from 152 to 203), and all functional independence measure dominants compared with the respective values on admission (Tables 1–3). She did not experience worsening of the symptoms (e.g. pain and spasticity) during hospitalization.

# Discussion

In this study, we performed intensive rehabilitation from the inflammatory phase in a patient with NMO. To our knowledge, there are no previous reports on the safety of physical therapy in patients with NMO during the acute phase. However, it has been considered that the performance of exercise during the acute phase of the disease can lead to deterioration of the patient's symptoms. Nevertheless, intensive physical therapy has recently been shown to have positive effects in patients with inflammatory myopathies.<sup>7,8</sup> This study showed that a physical therapy program did not exacerbate symptoms in a patient with NMO when performed cautiously based on the patient's degree of subjective fatigue and muscle pain. Therefore, we consider that a carefully supervised physical therapy program can be applied safely and effectively in patients with NMO, as well as in patients with inflammatory myopathies7,8 and neuromuscular disorders.9

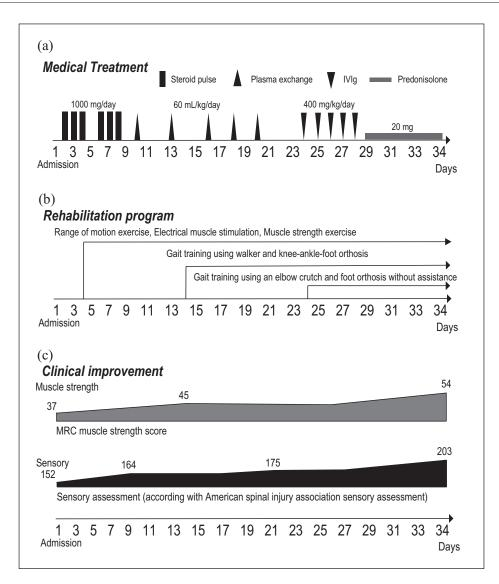

Figure 2. The clinical chart in a patient with NMO. (a) Medical treatment, (b) rehabilitation program, and (c) clinical improvement.

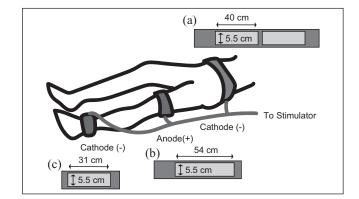

**Figure 3.** Belt electrodes were wrapped around the waist, distal parts of the thigh, and the crus of the paralyzed side. The waist electrode had a width of 5.5 cm and a length of 40 cm twice (a), the thigh electrode had a width 5.5 cm and a length 54 cm (b), and the crus electrode had a width 5.5 cm and a length 31 cm (c).

In most cases of NMO, treatment in the acute phase does not involve physical therapy until medical treatment has been completed. In this situation, many patients with NMO must stay in bed for 1-2 weeks. Previous studies have revealed that the bed rest leads to muscle disuse atrophy.<sup>10,11</sup> It has further been reported that muscle atrophy can even occur in healthy people, and may be apparent after only 5 to 10 days.<sup>10–12</sup> In recent studies, early physical therapy with medication resulted in effective physical outcomes in patients with several diseases, as long as the therapy was performed cautiously and was supervised by a medical doctor and/or physical therapist.<sup>7,13</sup> Therefore, starting physical therapy during the acute phase may also be important in patients with NMO. However, there are no reports on physical therapy in patients with NMO in the acute phase. In future research, it is necessary to increase the number of patients and consider the safety of physical therapy in the acute phase.

**Table 1.** The functional independence measurement score.

# Table 3. Sensory assessment.

FIM domains	Admission score	Discharge score			
Self-care					
Feeding	5	6			
Grooming	4	6			
Bathing	4	6			
Upper extremity dressing	4	6			
Lower extremity dressing	4	6			
Toileting	3	6			
Sphincter control					
Bladder	3	6			
Bowel	3	6			
Transfer					
Bed, chair, wheel chair	4	6			
Toilet	4	6			
Tub, shower	I	5			
Locomotion					
Walk/wheelchair	I	4			
Stair	I	4			
Communication					
Comprehensive	7	7			
Expression	6	7			
Social cognition					
Social interaction	7	7			
Problem-solving	7	7			
Memory	7	7			
Total	75	108			

FIM: functional independence measure.

 Table 2. Medical Research Council scale for muscle strength score.

Muscle		Admission	Discharge
Shoulder abductors	Left	I	4
	Right	5	5
Elbow flexors	Left	I	4
	Right	5	5
Wrist extensors	Left	2	4
	Right	5	5
Hip flexors	Left	I	4
	Right	5	5
Knee extensors	Left	I	4
	Right	5	5
Foot dorsiflexors	Left	I	4
	Right	5	5
Total (out of 60)	2	37	54

# Conclusion

We described a physical therapy program in a case of hemiplegia and sensory disorder caused by NMO. This study showed that a carefully supervised physical therapy program did not cause deterioration of the patient's symptoms.

		Admission		Discharge	
		Superficial sensation	Thermal nociception	Superficial sensation	Thermal nociception
C2	Left	2	2	2	2
	Right	2	2	2	2
C3	Left	I	I	2	2
	Right	2	2	2	2
C4	Left	I	I	2	2
	Right	2	2	2	2
C5	Left	I	I	2	2
	Right	2	2	2	2
C6	Left	I	I	2	2
	Right	2	2	2	2
C7	Left	I	I	2	2
	Right	2	2	2	2
C8	Left	I	I	2	2
	Right	2	2	2	2
ΤI	Left	I	I	I	2
	Right	2	2	2	2
T2	Left	I	I	I	2
	Right	2	2	2	2
Т3	Left	I	I	I	2
	Right	2	2	2	2
T4	Left	I	I	I	2
	Right	2	2	2	2
Т5	Left	-	-	-	2
	Right	2	2	2	2
Т6	Left	Ĩ	-	-	2
10	Right	2	2	2	2
Т7	Left	Ī	-	-	2
.,	Right	2	2	2	2
Т8	Left				2
10	Right	2	2	2	2
Т9	Left	2			2
17	Right	2	2	2	2
Т10	Left	2	2		2
110		2			2
<b>T</b> 11	Right		2	2	
ТП	Left	1	 2		2
TIO	Right	2	2	2	2
T12	Left	1	1	1	2
	Right	2	2	2	2
LI	Left	0	0	1	2
	Right	2	2	2	2
L2	Left	0	0	1	2
	Right	2	2	2	2
L3	Left	0	0	I	2
	Right	2	2	2	2
L4	Left	0	0	I	2
	Right	2	2	2	2
L5	Left	0	0	I	2
	Right	2	2	2	2
SI	Left	0	0	I	2
	Right	2	2	2	2

(Continued)

#### Table 3. (Continued)

		Admission		Discharge	
		Superficial sensation	Thermal nociception	Superficial sensation	Thermal nociception
S2	Left	0	0	I	2
	Right	2	2	2	2
S3	Left	0	0	I	2
	Right	2	2	2	2
S4-	Left	0	0	I	2
5	Right	2	2	2	2
Tota		152		203	

0: absent; 1: altered; 2: normal.

# **Declaration of conflicting interests**

The author(s) declared no potential conflicts of interest with respect to the research, authorship, and/or publication of this article.

#### Funding

The author(s) received no financial support for the research, authorship, and/or publication of this article.

### **Ethical approval**

Ethical approval to report this case was obtained from the Hiroshima University of Ethics Committee (approval no./ID: E-1171-1, Pg. 6, lines 106–108).

## **Informed consent**

Written informed consent was obtained from the patient(s) for their anonymized information to be published in this article (Pg. 7, lines 110–112).

# **ORCID** iD

Yuichi Nishikawa (ip) https://orcid.org/0000-0002-0088-8447

#### References

- Wingerchuk DM, Lennon VA, Lucchinetti CF, et al. The spectrum of neuromyelitis optica. *Lancet Neurol* 2007; 6: 805–815.
- Sato M, Sugiyama K, Kondo T, et al. Rehabilitation for paraplegia caused by neuromyelitis optica: a case report. *Spinal Cord* 2014; 52(Suppl. 3): S14–S15.
- Schreiber AL, Fried GW, Formal CS, et al. Rehabilitation of neuromyelitis optica (Devic syndrome): three case reports. *Am J Phys Med Rehabil* 2008; 87(2): 144–148.
- Kurtzke JF. Rating neurologic impairment in multiple sclerosis: an expanded disability status scale (EDSS). *Neurology* 1983; 33(11): 1444–1452.
- Paternostro-Sluga T, Grim-Stieger M, Posch M, et al. Reliability and validity of the Medical Research Council (MRC) scale and a modified scale for testing muscle strength in patients with radial palsy. *J Rehabil Med* 2008; 40(8): 665–671.
- Furlan JC, Fehlings MG, Tator CH, et al. Motor and sensory assessment of patients in clinical trials for pharmacological therapy of acute spinal cord injury: psychometric properties of the ASIA Standards. *J Neurotrauma* 2008; 25(11): 1273–1301.
- Nishikawa Y, Hosomi N, Ueno H, et al. Deviation in the recovery of the lower limb and respiratory muscles of patients with polymyositis: a preliminary clinical study. *J Phys Ther Sci* 2016; 28(9): 2652–2655.
- Spector SA, Lemmer JT, Koffman BM, et al. Safety and efficacy of strength training in patients with sporadic inclusion body myositis. *Muscle Nerve* 1997; 20(10): 1242–1248.
- Aitkens SG, McCrory MA, Kilmer DD, et al. Moderate resistance exercise program: its effect in slowly progressive neuromuscular disease. *Arch Phys Med Rehabil* 1993; 74(7): 711–715.
- Kortebein P, Ferrando A, Lombeida J, et al. Effect of 10 days of bed rest on skeletal muscle in healthy older adults. *JAMA* 2007; 297: 1772–1774.
- Ferrando AA, Paddon-Jones D, Hays NP, et al. EAA supplementation to increase nitrogen intake improves muscle function during bed rest in the elderly. *Clin Nutr* 2010; 29(1): 18–23.
- Dirks ML, Wall BT, Snijders T, et al. Neuromuscular electrical stimulation prevents muscle disuse atrophy during leg immobilization in humans. *Acta Physiol* 2014; 210(3): 628–641.
- AVERT Trial Collaboration group. Efficacy and safety of very early mobilisation within 24 h of stroke onset (AVERT): a randomised controlled trial. *Lancet* 2015; 386: 46–55.