Gallbladder cancer harboring ERBB2 mutation on the primary and metastatic site: A case report

メタデータ	言語: eng
	出版者:
	公開日: 2021-06-28
	キーワード (Ja):
	キーワード (En):
	作成者:
	メールアドレス:
	所属:
URL	https://doi.org/10.24517/00062707
0.112	This work is licensed under a Creative Commons

This work is licensed under a Creative Commons Attribution-NonCommercial-ShareAlike 3.0 International License.



0 \mathcal{O} N/

Submit a Manuscript: https://www.f6publishing.com

World | Gastrointest Oncol 2019 September 15; 11(9): 761-767

DOI: 10.4251/wjgo.v11.i9.761

ISSN 1948-5204 (online)

CASE REPORT

Gallbladder cancer harboring *ERBB2* mutation on the primary and metastatic site: A case report

Chiaki Inagaki, Daichi Maeda, Akie Kimura, Toru Otsuru, Yoshifumi Iwagami, Naohiro Nishida, Daisuke Sakai, Ryo Shitotsuki, Shinichi Yachida, Yuichiro Doki, Taroh Satoh

ORCID number: Chiaki Inagaki (0000-0003-1282-232X); Daichi Maeda (0000-0002-9783-1534); Akie Kimura (0000-0002-5364-0963); Toru Otsuru (0000-0001-7615-3124); Yoshifumi Iwagami (0000-0001-8029-5686); Naohiro Nishida (0000-0003-3216-8513); Daisuke Sakai (0000-0002-9436-7553); Ryo Shirotsuki (0000-0002-0629-4025); Shinichi Yachida (0000-0001-5507-4566); Yuichiro Doki (0000-0001-7346-0209); Taroh Satoh (0000-0002-4615-2638).

Author contributions: Inagaki C and Satoh T collected the patients' clinical data, reviewed the literature and drafted the manuscript; Maeda D performed pathological examination and clinical annotation of NGS sequence data and drafted the manuscript, Kimura A and Otsuru T collected the patients' clinical data and contributed to manuscript drafting, Shirotsuki R and Yachida S performed clinical annotation of NGS sequence data and drafted the manuscript; Iwagami Y, Nishida N, Sakai D and Doki Y were contributed for the revision of the manuscript for important intellectual content, all authors issued final approval for the version to be submitted.

Informed consent statement:

Informed written consent was obtained from the patient for publication of this report and any accompanying images.

Conflict-of-interest statement: Dr.

Chiaki Inagaki, Akie Kimura, Toru Otsuru, Naohiro Nishida, Daisuke Sakai, Taroh Satoh, Department of Frontier Science for Cancer and Chemotherapy, Osaka University Graduate School of Medicine, Suita 5650871, Osaka, Japan

World Journal of *Gastrointestinal*

Oncology

Daichi Maeda, Department of Clinical Genomics, Osaka University Graduate School of Medicine, Suita 5650871, Osaka, Japan

Toru Otsuru, Yoshifumi lwagami, Naohiro Nishida, Yuichiro Doki, Department of Gastroenterological Surgery, Osaka University Graduate School of Medicine, Suita 5650871, Osaka, Japan

Daisuke Sakai, Ryo Shitotsuki, Center for Cancer Genomics and Personalized Medicine, Osaka University Graduate School of Medicine, Suita 5650871, Osaka, Japan

Shinichi Yachida, Department of Cancer Genome Informatics, Osaka University Graduate School of Medicine, Suita 5650871, Osaka, Japan

Corresponding author: Taroh Satoh, MD, PhD, Professor, Department of Frontier Science for Cancer and Chemotherapy, Osaka University Graduate School of Medicine, E21-19, 2-2, Yamadaoka, Suita 5650871, Osaka, Japan. taroh@cfs.med.osaka-u.ac.jp **Telephone:** +81-6-68792641 **Fax:** +81-6-68792639

Abstract

BACKGROUND

Bile duct cancer constitutes gallbladder cancer (GBC), intrahepatic cholangiocarcinoma (ICA), and extrahepatic cholangiocarcinoma (ECA). These three entities show morphological and immunohistochemical resemblance so that it is difficult to differentiate between primary ICA and liver metastasis of GBC, which sometimes becomes a point of discussion in clinical practice. Although these cancers demonstrate significant differences in their mutational landscape, several reports demonstrated shared genomic alteration in paired primary and metastatic site aids in distinguishing metastatic recurrence from second primary cancers.

CASE SUMMARY

We present a 73-year-old female patient who underwent curative resection for GBC harboring epidermal growth factor receptor 2 (ERBB2) activating mutation on next-generation sequencing (NGS)-based genomic testing. One year later, a



[®] WJGO https://www.wjgnet.com

Satoh reports other from Merck Serono Co., Ltd, other from Takeda Pharmaceutical Company, other from Eli Lilly and Company, other from Bristol Myers Squib, other from Yakult Honsha, other from Ono Pharmaceutical Co., Ltd, other from Chugai Pharmaceutical Co., Ltd, from null, other from Takara Bio INC, outside the submitted work.

CARE Checklist (2016) statement:

The authors have read the CARE Checklist (2016), and the manuscript was prepared and revised according to the CARE Checklist (2016).

Open-Access: This article is an open-access article which was selected by an in-house editor and fully peer-reviewed by external reviewers. It is distributed in accordance with the Creative Commons Attribution Non Commercial (CC BY-NC 4.0) license, which permits others to distribute, remix, adapt, build upon this work non-commercially, and license their derivative works on different terms, provided the original work is properly cited and the use is non-commercial. See: http://creativecommons.org/licen ses/by-nc/4.0/

Manuscript source: Unsolicited manuscript

Received: May 16, 2019 Peer-review started: May 21, 2019 First decision: July 31, 2019 Revised: August 6, 2019 Accepted: August 27, 2019 Article in press: August 28, 2019 Published online: September 15, 2019

P-Reviewer: Tajiri K, Barreto SG S-Editor: Zhang L L-Editor: A E-Editor: Qi LL



hepatic lesion was observed on follow-up imaging and she underwent surgical resection for a pathological diagnosis. The histological findings of the hepatic lesion were similar to those of the primary lesion. Additionally, using NGS panel testing, the hepatic lesion was found to have *ERBB2* activating mutation, which is the identical mutation detected in the sequencing result of the primary site. ERBB2 activating mutation occurs more frequently in GBC than ICA and ECA. Therefore, in the present case, we think this molecular finding potentiated the diagnosis of the liver mass toward a metastatic recurrence. Additionally, this patient underwent *HER2*-targeted treatment with lapatinib in combination with capecitabin and obtained clinical benefit.

CONCLUSION

This case illustrated NGS panel usefulness in distinguishing GBC recurrence from second primary cancer and *HER2*-targeted agent efficacy on *ERBB2* mutated GBC.

Key words: Gall bladder cancer; Bile duct cancer; *ERBB2* mutation; Precision medicine; Mutation-driven targeted treatment; Case report

©The Author(s) 2019. Published by Baishideng Publishing Group Inc. All rights reserved.

Core tip: We present a case report of a patient with gallbladder cancer (GBC) harboring epidermal growth factor receptor 2 (*ERBB2*) hotspot extracellular domain mutation (Ser310Phe) on both the primary site and metachronous liver metastasis. Given that pathological differentiation between hepatic metastasis and primary cancer of the liver is often difficult, next-generation sequencing panel could be a novel option for patients who need to distinguish a metastatic lesion from a second malignancy, which would affect staging and the treatment strategy. This case also illustrated the benefit of the *HER2*-targeted agent in the treatment of GBC harboring *ERBB2* activating mutation.

Citation: Inagaki C, Maeda D, Kimura A, Otsuru T, Iwagami Y, Nishida N, Sakai D, Shitotsuki R, Yachida S, Doki Y, Satoh T. Gallbladder cancer harboring *ERBB2* mutation on the primary and metastatic site: A case report. *World J Gastrointest Oncol* 2019; 11(9): 761-767

URL: https://www.wjgnet.com/1948-5204/full/v11/i9/761.htm **DOI**: https://dx.doi.org/10.4251/wjgo.v11.i9.761

INTRODUCTION

Gallbladder cancer (GBC) is an uncommon malignancy with an aggressive clinical course. Its prevalence varies among geographical areas and is higher in Asia and the Andes region^[1]. GBC constitutes bile duct cancer along with intrahepatic cholangiocarcinoma (ICA) and extrahepatic cholangiocarcinoma (ECA). However, these are distinct entities with significant differences in their mutational landscape^[2]. For example, isocitrate dehydrogenase 1 or 2 mutations, breast cancer *1* associated protein-1 mutations, and fibroblast growth factor receptors fusions are frequently seen in ICA, whereas Kirsten rat sarcoma viral oncogene homolog and, mothers against decapentaplegic homolog 4 mutations are more likely to occur in ECA. However, GBC has a high frequency of avian erythroblastosis oncogene B2 (ERBB2), transformation-related protein 53 (TP53), and cyclin-dependent kinase inhibitor 2A mutations.

Generally, surgical resection is the only curative option for localized GBC, and chemotherapy is the primary treatment for unresectable or recurrent disease. Despite recent advances in the treatments, more than half of the patients have experienced a recurrence after radical resection and prognosis of metastatic disease is very poor with 5-year survival around 5%^[3,4]. The liver is the most common site of recurrence in GBC^[4]. The histological differentiation between primary ICA and liver metastasis of GBC is often difficult owing to morphological and immunohistochemical resemblance, whereas the distinction between the metastasis of the primary malignancy and newly developed second primary malignancy is clinically important for accurate staging and tailoring treatment strategies^[5]. Reflecting recent technical



[®] WJGO https://www.wjgnet.com

advances in high-throughput next-generation sequencing, there are several reports describing the utility of genomic profiling in the differential diagnosis of a metastatic recurrence and distinguishing it from second primary malignancy^[6].

Here, we present a case report of a patient with GBC harboring *ERBB2* activating mutation on both the primary site and metachronous liver metastasis, which aids in the differentiation from secondary malignancy. Additionally, this patient was treated with human epidermal growth factor receptor-2 (*HER2*)-targeted agent, lapatinib, and achieved clinical benefits.

CASE PRESENTATION

Chief complaints

The patient was a previously healthy 73-year-old female who underwent curative resection for GBC (pT2N0M0 according to the eighth International union against cancer TNM classification). We performed next-generation sequencing (NGS)-based genomic profiling of the resected specimen using the NGS gene panel, Oncomine[®] Comprehensive Assay version 3 (OCA v.3, Thermo Fisher Scientific), which revealed *ERBB2* Ser310Phe (c.929C>T; VAF, 18%) and *TP53* Ser241Tyr (c.722C>A; VAF, 19%) mutations. One year later, a hepatic lesion was observed on follow-up imaging and she underwent surgical total biopsy for a pathological diagnosis.

History of present illness

A patient had no symptoms and was in good health at the time of total biopsy.

History of past illness

The patient had no previous medical history.

Physical examination and laboratory testing

The patient's physical examination was not remarkable and laboratory testing was within normal limits, including tumor markers, such as *CA19-9* and *CEA*.

Imaging Examination

Contrasted computed tomography (CT) showed an ill-defined low attenuation lesion in the posterior lobe of the liver (Figure 1).

Further diagnostic work-up

The hepatic lesion was histologically diagnosed as well-differentiated adenocarcinoma and the histological findings of the hepatic lesion were similar to those of GBC (Figure 2). Therefore, the lesion was considered a metastasis. Moreover, we performed genomic profiling from the liver tumor using the NGS panel, Oncomine® Target Test system (OTT, Thermo Fisher Scientific). This revealed *ERBB2* Ser310Phe (c.929C>T; VAF, 26%), which was identical to the mutation detected in the sequencing result of the primary site; thus, the liver tumor was the most consistent with a metastasis of GBC rather than localized ICC. To evaluate *HER2* overexpression in tumor cells, we performed immunohistochemistry of *HER2*, which was negative (*HER2* score 0). Since *TP53* was not included in the gene list of OTTs, *TP53* mutation status at the metastatic site was not assessed.

FINAL DIAGNOSIS

The final diagnosis of the presented case is hepatic recurrence of GBC.

TREATMENT

After the total biopsy of liver metastasis, she was treated with two standard chemotherapy regimens, namely gemcitabine and cisplatin, and TS-1; however, her disease did not obtain clinical benefit from these treatments. After six months from hepatic resection, she was confirmed to have a progressive disease during second-line chemotherapy. At that time, she had liver and pulmonary recurrence, as well as pulmonary and inferior vena cava tumor embolism, which caused tachycardia and peripheral edema.

Considering no standard treatment beyond second-line for GBC, we treated the patient with lapatinib with a combination of capecitabine (lapatinib at a dose of 1250 mg per day continuously plus capecitabine at a dose of 2000 mg per square meter of

wJGO https://www.wjgnet.com

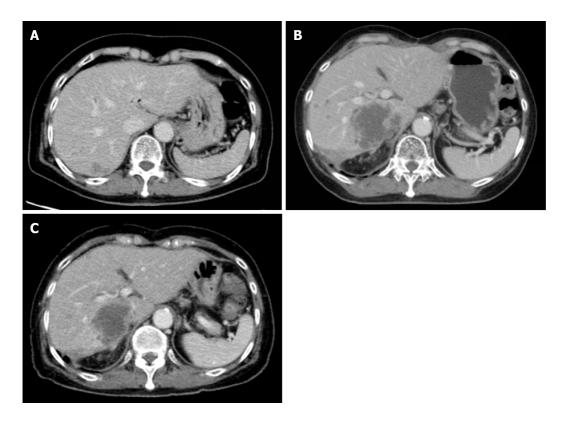

Figure 1 Contrasted computed tomography images. A: Contrasted computed tomography scan before surgical biopsy. A hypoattenuating lesion with ill-defined margins was observed in the posterior lobe of the liver; B and C: Comparative contrasted computed tomography scan before (B), and after (C) 2 cycles of lapatinib and capecitabine treatment. Hepatic metastases were reduced in size and tumor emboli in inferior vena cava (arrow heads) was mostly disappeared with the therapy.

body-surface area on days 1 through 14 of a 21 d cycle) based on the accumulating preclinical and clinical evidence that tumors with *ERBB2* mutation benefit from *HER2*-targeted treatment.

OUTCOME AND FOLLOW-UP

Within a week of treatment, she experienced major subjective clinical improvement, which included resolution of peripheral edema. After 2 cycles of treatment, contrasted CT imaging showed a decrease in the size of tumor emboli and hepatic lesions (Figure 1). However, after 4 cycles of treatment, the patient discontinued treatment due to grade 3 mucositis. Mucositis was gradually subsided over two weeks after discontinuation of the treatment. One month after discontinuation, her disease progressed, and she chose best supportive care.

DISCUSSION

We observed the same *ERBB2* Ser310Phe mutation in the primary tumors, as well as the metachronous hepatic lesion of this patient using NGS panels. We believe this molecular finding potentiated the diagnosis of the liver mass toward a metastatic recurrence. In addition, this patient exhibited a favorable effect of the *HER2*-targeted agent on GBC with *ERBB2* activating mutation.

Histologically, metastatic adenocarcinoma of the biliary tract cannot be distinguished from ICA or pancreatic origin owing to similarities in appearance and immunohistochemical staining patterns^[5]. In addition, there is no particular method established to assess genetic relationships and clonality in primary and metastatic sites in malignancy. However, limited studies have shown the potential of genetic profiling to distinguish between a metastatic recurrence of the primary cancer and newly developed second primary cancer in several malignancies^[6-8]. Previous reports demonstrated shared genomic alteration in paired primary and metastatic sites was useful in differentiating multifocal non-small cell lung cancer from intrapulmonary metastasis^[7,8]. Moreover, Vignot *et al*^[9] showed that genomic profiles of the first metastatic recurrent sites are highly concordant to the primary site in colorectal

Baishideng[®] WJGO https://www.wjgnet.com

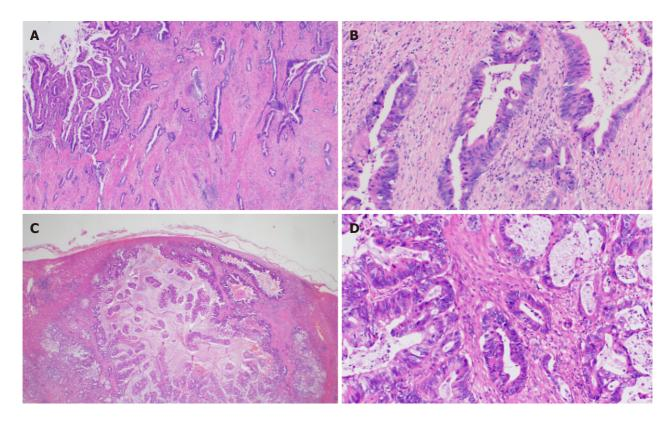

Figure 2 Tumor histology. A: Low-power microscopic view of the gallbladder cancer. The tumor cells form tubules of variable sizes. The tumor infiltrates deeply into the gallbladder wall; B: High-power microscopic view of the gallbladder cancer. Atypical columnar cells with enlarged nuclei grow in tubular structures. Stromal fibrosis and inflammation are also observed; C: Low-power microscopic view of the hepatic lesion. Adenocarcinoma with vaguely nodular contour involves the liver parenchyma; D: High-power microscopic view of the hepatic lesion. Glandular structure is predominant. The tumor cells have enlarged nuclei with coarse chromatin. Multiple mitoses are observed.

cancer. In the present case, the primary site and hepatic lesion shared the identical ERBB2 mutation. ERBB2 mutations are relatively frequent (9%-10%) in GBC, in contrast to ICA, as shown in previous studies^[10-12]. Currently, there are no reports evaluating the concordance between primary and metastatic sites in CA; however, we considered this molecular finding supported the diagnosis of metastatic recurrence rather than the primary carcinoma of liver origin.

Additionally, ERBB2 Ser310Phe is a known activating hotspot mutation in the extracellular domain^[13]. The growing body of preclinical evidence and early phase trials supports HER2-targeted therapy for cancers harboring ERBB2 activating mutations, whereas standardized molecular treatment has not been determined for this population^[14-16]. Furthermore, the efficacy of HER2-targeted treatment on ERBB2mutated tumors seems to vary between tumor types and mutation loci. Neratinib is an irreversible pan-HER tyrosine kinase inhibitor and clinical efficacy of neratinib for various ERBB2-mutated cancers was evaluated in the basket trial^[17]. Neratinib exhibited the greatest activity in patients with breast cancer [Overall response rate; ORR 32% (8/25)], followed by biliary tract cancer [ORR 22.2% (2/9)). When stratified by a mutant allele, response was greatest in patients with kinase domain hotspot mutation [ORR 21.4% (9/42)], followed by Ser310 mutation [ORR 10% (3/30)] and exon 20 insertion mutation [ORR 7.1% (2/28)]. Among two biliary tract cancer patients with ERBB2 Ser310 mutation included in this trial, one patient responded to neratinib. Ado-trastuzumab emtansine, a HER2-targeted antibody-drug conjugate linking trastuzumab with emtansine, demonstrated ORR of 44% (8/18) for patients with lung cancer harboring ERBB2 mutation, including Ser310, in phase II basket trial; however, to the best of our knowledge, there are no reports evaluating its benefit for GBC with *ERBB2* mutation^[18]. Javle *et al*^[19] reported a case series of biliary tract cancer harboring *ERBB2* mutations. In this report, one cholangial cancer patient with *ERBB2* Ser310 mutation treated with trastuzumab, a humanized monoclonal antibody directed to HER2, in combination with FOLFOX, was not effective. Our patient obtained clinical benefit from lapatinib and capecitabin combination treatment. Lapatinib is a dual tyrosine kinase inhibitor that targets epidermal growth factor receptor and HER2 and the combination treatment of lapatinib and capecitabin was evaluated initially in HER2 positive breast cancer patients and showed prolonged survival with tolerable toxicity^[20]. A previous case report indicated substantial efficacy



of this combination treatment in a patient with metastatic extramammary Paget's disease harboring *ERBB2* Ser310 mutation^[21]. Given that TS-1 monotherapy, which is oral fluoropyrimidine as with capecitabin, was prescribed as second line treatment and was not effective to this patient, modest benefit from this combination treatment would be attributed to lapatinib. As both lapatinib and capecitabin are off-label use in Japan for patients with cholangiocarcinoma, we prescribed these agents following patients' written consent.

CONCLUSION

This case highlighted the usefulness of NGS panels in distinguishing hepatic metastasis from primary cancer of the liver, which sometimes becomes a point of discussion in daily practice. Although we need a large cohort for verification, NGS panel may be a novel option for patients who need to distinguish a metastatic lesion from a second malignancy, which would affect staging and treatment strategies.

This case also illustrated the value of lapatinib in combination with capecitabine in the treatment of GBC harboring *ERBB2* activating mutation. We recognized *HER2*-targeted agent as a potential treatment for *ERBB2* mutated tumors. Further investigation of *HER2*-targeted agent in this population is warranted.

ACKNOWLEDGEMENTS

We thank SCRUM-Japan, nation-wide cancer genome screening and patient registry program, which provided genomic tests free of charge using the NSG panel OCA v.3 for the participants, including this patient.

REFERENCES

- Bray F, Ferlay J, Soerjomataram I, Siegel RL, Torre LA, Jemal A. Global cancer statistics 2018: GLOBOCAN estimates of incidence and mortality worldwide for 36 cancers in 185 countries. *CA Cancer J Clin* 2018; 68: 394-424 [PMID: 30207593 DOI: 10.3322/caac.21492]
- Fujimoto A, Furuta M, Totoki Y, Tsunoda T, Kato M, Shiraishi Y, Tanaka H, Taniguchi H, Kawakami Y, Ueno M, Gotoh K, Ariizumi S, Wardell CP, Hayami S, Nakamura T, Aikata H, Arihiro K, Boroevich KA, Abe T, Nakano K, Maejima K, Sasaki-Oku A, Ohsawa A, Shibuya T, Nakamura H, Hama N, Hosoda F, Arai Y, Ohashi S, Urushidate T, Nagae G, Yamamoto S, Ueda H, Tatsuno K, Ojima H, Hiraoka N, Okusaka T, Kubo M, Marubashi S, Yamada T, Hirano S, Yamamoto M, Ohdan H, Shimada K, Ishikawa O, Yamaue H, Chayama K, Miyano S, Aburatani H, Shibata T, Nakagawa H. Whole-genome mutational landscape and characterization of noncoding and structural mutations in liver cancer. *Nat Genet* 2016; 48: 500-509 [PMID: 27064257 DOI: 10.1038/ng.3547]
- 3 Takahashi Y, Ebata T, Yokoyama Y, Igami T, Sugawara G, Mizuno T, Nimura Y, Nagino M. Surgery for Recurrent Biliary Tract Cancer: A Single-center Experience With 74 Consecutive Resections. *Ann Surg* 2015; 262: 121-129 [PMID: 25405563 DOI: 10.1097/SLA.00000000000827]
- 4 **Boutros C**, Gary M, Baldwin K, Somasundar P. Gallbladder cancer: past, present and an uncertain future. Surg Oncol 2012; **21**: e183-e191 [PMID: 23025910 DOI: 10.1016/j.suronc.2012.08.002]
- 5 Shimonishi T, Miyazaki K, Nakanuma Y. Cytokeratin profile relates to histological subtypes and intrahepatic location of intrahepatic cholangiocarcinoma and primary sites of metastatic adenocarcinoma of liver. *Histopathology* 2000; 37: 55-63 [PMID: 10931219 DOI: 10.1046/j.1365-2559.2000.00932.x]
- 6 Weinberg BA, Gowen K, Lee TK, Ou SI, Bristow R, Krill L, Almira-Suarez MI, Ali SM, Miller VA, Liu SV, Klempner SJ. Comprehensive Genomic Profiling Aids in Distinguishing Metastatic Recurrence from Second Primary Cancers. *Oncologist* 2017; 22: 152-157 [PMID: 28193735 DOI: 10.1634/theoncologist.2015-0511]
- 7 Klempner SJ, Ou SH, Costa DB, VanderLaan PA, Sanford EM, Schrock A, Gay L, Ali SM, Miller VA. The Clinical Use of Genomic Profiling to Distinguish Intrapulmonary Metastases From Synchronous Primaries in Non-Small-Cell Lung Cancer: A Mini-Review. *Clin Lung Cancer* 2015; 16: 334-339.e1 [PMID: 25911330 DOI: 10.1016/j.cllc.2015.03.004]
- 8 Patel SB, Kadi W, Walts AE, Marchevsky AM, Pao A, Aguiluz A, Mudalige T, Liu Z, Deng N, Lopategui J. Next-Generation Sequencing: A Novel Approach to Distinguish Multifocal Primary Lung Adenocarcinomas from Intrapulmonary Metastases. J Mol Diagn 2017; 19: 870-880 [PMID: 28866070 DOI: 10.1016/j.jmoldx.2017.07.006]
- 9 Vignot S, Lefebvre C, Frampton GM, Meurice G, Yelensky R, Palmer G, Capron F, Lazar V, Hannoun L, Miller VA, André F, Stephens PJ, Soria JC, Spano JP. Comparative analysis of primary tumour and matched metastases in colorectal cancer patients: evaluation of concordance between genomic and transcriptional profiles. *Eur J Cancer* 2015; **51**: 791-799 [PMID: 25797355 DOI: 10.1016/j.ejca.2015.02.012]
- Jiao Y, Pawlik TM, Anders RA, Selaru FM, Streppel MM, Lucas DJ, Niknafs N, Guthrie VB, Maitra A, Argani P, Offerhaus GJA, Roa JC, Roberts LR, Gores GJ, Popescu I, Alexandrescu ST, Dima S, Fassan M, Simbolo M, Mafficini A, Capelli P, Lawlor RT, Ruzzenente A, Guglielmi A, Tortora G, de Braud F, Scarpa A, Jarnagin W, Klimstra D, Karchin R, Velculescu VE, Hruban RH, Vogelstein B, Kinzler KW, Papadopoulos N, Wood LD. Exome sequencing identifies frequent inactivating mutations in BAP1, ARID1A and PBRM1 in intrahepatic cholangiocarcinomas. *Nat Genet* 2013; 45: 1470-1473 [PMID: 24185509 DOI: 10.1038/ng.2813]

- 11 Li M, Zhang Z, Li X, Ye J, Wu X, Tan Z, Liu C, Shen B, Wang XA, Wu W, Zhou D, Zhang D, Wang T, Liu B, Qu K, Ding Q, Weng H, Ding Q, Mu J, Shu Y, Bao R, Cao Y, Chen P, Liu T, Jiang L, Hu Y, Dong P, Gu J, Lu W, Shi W, Lu J, Gong W, Tang Z, Zhang Y, Wang X, Chin YE, Weng X, Zhang H, Tang W, Zheng Y, He L, Wang H, Liu Y, Liu Y. Whole-exome and targeted gene sequencing of gallbladder carcinoma identifies recurrent mutations in the ErbB pathway. *Nat Genet* 2014; 46: 872-876 [PMID: 24997986 DOI: 10.1038/ng.3030]
- 12 Ueno M, Morizane C, Kawamoto Y, Takahashi H, Naruge D, Shimizu S, Nakamura K, Nakajima TE, Kato T, Kudo T, Mizuno N, Ohtsubo K, Itoh S, Ishii H, Sudo T, Nomura S, Fujii S, Shitara K, Ohtsu A, Yoshino T. 716P The nationwide cancer genome screening project in Japan, SCRUM-Japan GI-screen: Efficient identification of cancer genome alterations in advanced biliary tract cancer 2017. Ann Oncol 2017; 28: v209-v268
- 13 Greulich H, Kaplan B, Mertins P, Chen TH, Tanaka KE, Yun CH, Zhang X, Lee SH, Cho J, Ambrogio L, Liao R, Imielinski M, Banerji S, Berger AH, Lawrence MS, Zhang J, Pho NH, Walker SR, Winckler W, Getz G, Frank D, Hahn WC, Eck MJ, Mani DR, Jaffe JD, Carr SA, Wong KK, Meyerson M. Functional analysis of receptor tyrosine kinase mutations in lung cancer identifies oncogenic extracellular domain mutations of ERBB2. *Proc Natl Acad Sci U S A* 2012; 109: 14476-14481 [PMID: 22908275 DOI: 10.1073/pnas.1203201109]
- 14 Connell CM, Doherty GJ. Activating HER2 mutations as emerging targets in multiple solid cancers. ESMO Open 2017; 2: e000279 [PMID: 29209536 DOI: 10.1136/esmoopen-2017-000279]
- 15 Iyer P, Shrikhande SV, Ranjan M, Joshi A, Gardi N, Prasad R, Dharavath B, Thorat R, Salunkhe S, Sahoo B, Chandrani P, Kore H, Mohanty B, Chaudhari V, Choughule A, Kawle D, Chaudhari P, Ingle A, Banavali S, Gera P, Ramadwar MR, Prabhash K, Barreto SG, Dutt S, Dutt A. ERBB2 and KRAS alterations mediate response to EGFR inhibitors in early stage gallbladder cancer. *Int J Cancer* 2019; 144: 2008-2019 [PMID: 30304546 DOI: 10.1002/ijc.31916]
- 16 Barreto SG, Dutt A, Chaudhary A. A genetic model for gallbladder carcinogenesis and its dissemination. Ann Oncol 2014; 25: 1086-1097 [PMID: 24705974 DOI: 10.1093/annonc/mdu006]
- 17 Hyman DM, Piha-Paul SA, Won H, Rodon J, Saura C, Shapiro GI, Juric D, Quinn DI, Moreno V, Doger B, Mayer IA, Boni V, Calvo E, Loi S, Lockhart AC, Erinjeri JP, Scaltriti M, Ulaner GA, Patel J, Tang J, Beer H, Selcuklu SD, Hanrahan AJ, Bouvier N, Melcer M, Murali R, Schram AM, Smyth LM, Jhaveri K, Li BT, Drilon A, Harding JJ, Iyer G, Taylor BS, Berger MF, Cutler RE, Xu F, Butturini A, Eli LD, Mann G, Farrell C, Lalani AS, Bryce RP, Arteaga CL, Meric-Bernstam F, Baselga J, Solit DB. HER kinase inhibition in patients with HER2- and HER3-mutant cancers. *Nature* 2018; 554: 189-194 [PMID: 29420467 DOI: 10.1038/nature25475]
- 18 Li BT, Shen R, Buonocore D, Olah ZT, Ni A, Ginsberg MS, Ulaner GA, Offin M, Feldman D, Hembrough T, Cecchi F, Schwartz S, Pavlakis N, Clarke S, Won HH, Brzostowski EB, Riely GJ, Solit DB, Hyman DM, Drilon A, Rudin CM, Berger MF, Baselga J, Scaltriti M, Arcila ME, Kris MG. Ado-Trastuzumab Emtansine for Patients With HER2-Mutant Lung Cancers: Results From a Phase II Basket Trial. J Clin Oncol 2018; 36: 2532-2537 [PMID: 29989854 DOI: 10.1200/JCO.2018.77.9777]
- 19 Javle M, Churi C, Kang HC, Shroff R, Janku F, Surapaneni R, Zuo M, Barrera C, Alshamsi H, Krishnan S, Mishra L, Wolff RA, Kaseb AO, Thomas MB, Siegel AB. HER2/neu-directed therapy for biliary tract cancer. *J Hematol Oncol* 2015; 8: 58 [PMID: 26022204 DOI: 10.1186/s13045-015-0155-z]
- 20 Cameron D, Casey M, Oliva C, Newstat B, Imwalle B, Geyer CE. Lapatinib plus capecitabine in women with HER-2-positive advanced breast cancer: final survival analysis of a phase III randomized trial. Oncologist 2010; 15: 924-934 [PMID: 20736298 DOI: 10.1634/theoncologist.2009-0181]
- 21 Vornicova O, Hershkovitz D, Yablonski-Peretz T, Ben-Itzhak O, Keidar Z, Bar-Sela G. Treatment of metastatic extramammary Paget's disease associated with adnexal adenocarcinoma, with anti-HER2 drugs based on genomic alteration ERBB2 S310F. *Oncologist* 2014; 19: 1006-1007 [PMID: 25085898 DOI: 10.1634/theoncologist.2014-0054]

Raishideng® WJGO https://www.wjgnet.com



Published By Baishideng Publishing Group Inc 7041 Koll Center Parkway, Suite 160, Pleasanton, CA 94566, USA Telephone: +1-925-2238242 Fax: +1-925-2238243 E-mail: bpgoffice@wjgnet.com Help Desk:https://www.f6publishing.com/helpdesk https://www.wjgnet.com



© 2019 Baishideng Publishing Group Inc. All rights reserved.