Dynamic expression of tenascin-C after myocardial ischemia and reperfusion: Assessment by 125i-anti-tenascin-c antibody imaging

メタデータ 言語: eng 出版者: 公開日: 2022-02-17 キーワード (Ja): キーワード (En): 作成者: メールアドレス: 所属: URL https://doi.org/10.24517/00065225

This work is licensed under a Creative Commons Attribution-NonCommercial-ShareAlike 3.0 International License.



Dynamic Expression of Tenascin-C After Myocardial Ischemia and Reperfusion: Assessment by ¹²⁵I-Anti-Tenascin-C Antibody Imaging

Junichi Taki¹, Anri Inaki¹, Hiroshi Wakabayashi¹, Kyoko Imanaka-Yoshida², Kazuma Ogawa³, Michiaki Hiroe⁴, Kazuhiro Shiba⁵, Toshimichi Yoshida², and Seigo Kinuya^{1,6}

¹Department of Nuclear Medicine, Kanazawa University Hospital, Kanazawa, Japan; ²Department of Pathology, Mie University School of Medicine, Mie, Japan; ³Graduate School of Natural Science and Technology, Kanazawa University, Kanazawa, Japan; ⁴Department of Nephrology and Cardiology, International Medical Center of Japan, Tokyo, Japan; ⁵Division of Tracer Kinetics, Advanced Science Research Center, Kanazawa University, Kanazawa, Japan; and ⁶Department of Biotracer Medicine, Kanazawa University Graduate School of Medical Sciences, Kanazawa, Japan

Tenascin-C, an extracellular matrix glycoprotein, appears only in the early stages of embryonic development. It is not normally expressed in the adult heart but does reappear transiently in distinct areas in association with active tissue remodeling. The aim of this study was to explore serial changes in the expression of tenascin-C after myocardial ischemia and reperfusion, using ¹²⁵I-labeled anti-tenascin-C antibody (¹²⁵I-TNC-Ab) in a rat model of acute ischemia and reperfusion. Methods: The left coronary artery was occluded for 20 or 30 min, followed by reperfusion for 1, 3, or 7 d in rats with 20 min of ischemia and for 1, 3, 7, 14, or 28 d in rats with 30 min of ischemia. At the time of the study, ¹²⁵I-TNC-Ab (1.0–2.5 MBq) was injected. Three to 5 h later, to verify the area at risk, ^{99m}Tc-methoxyisobutylisonitrile (100–200 MBq) was injected intravenously just after the left coronary artery reocclusion and the rats were sacrificed 1 min later. Dual-tracer autoradiography was performed to assess 125I-TNC-Ab uptake and the area at risk. Results: In rats with 20 min of ischemia, ¹²⁵I-TNC-Ab uptake peaked at 3 d after reperfusion, followed by faint uptake after 7 d (uptake ratios at 1, 3, and 7 d after reperfusion were 1.81 \pm 0.53, 2.46 \pm 0.79, and 1.23 \pm 0.17, respectively [P < 0.05 vs. 3 d]). In rats with 30 min of ischemia, uptake was high at 1 and 3 d after reperfusion (2.99 \pm 0.90 and 2.71 \pm 0.80, respectively), decreased at 7 and 14 d (1.94 \pm 0.23 and 2.06 ± 0.37 , respectively), and was weak at 28 d (1.47 \pm 0.27, P < 0.005 vs. 1 d, P < 0.05 vs. 3 d). **Conclusion:** These data indicate that 125I-TNC-Ab imaging may be a way to monitor myocardial injury and its repair process after ischemia and reperfusion by visualizing tenascin-C expression.

Key Words: tenascin-C; ¹²⁵I-anti-tenascin-C-antibody; myocardial ischemia; reperfusion; autoradiography

J Nucl Med 2010; 51:1116–1122 DOI: 10.2967/jnumed.109.071340

Received Oct. 5, 2009; revision accepted Mar. 17, 2010. For correspondence or reprints contact: Junichi Taki, Department of Nuclear Medicine, Kanazawa University Hospital, 13-1 Takara-machi, Kanazawa, 920-8641, Japan.

E-mail: taki@med.kanazawa-u.ac.jp COPYRIGHT © 2010 by the Society of Nuclear Medicine, Inc. Cardiac repair after myocardial infarction is regulated thorough activation and repression of the acute inflammatory process, followed by timely infiltration of the infarcted myocardium with myofibroblasts. These secrete large amounts of extracellular matrix proteins, leading to formation of collagen-based scar tissue in the infarct. Inflammatory and fibrotic processes are critically involved in the pathogenesis of ventricular remodeling, which is a significant predictor of left ventricular dysfunction and an adverse prognosis (1). Extracellular matrix and cardiac cells are essential for maintaining the integrity of cardiac tissue and play an important role not only in structural and mechanical support but also in modulation of cell function.

It has been reported that tenascin-C, an extracellular matrix glycoprotein, could provide important biologic signaling that influences cell motility, proliferation, differentiation, survival, or apoptosis via cellular–extracellular matrix interaction during remodeling of various tissues (2,3). Tenascin-C appears in the heart only in the early stages of embryonic development and is not normally expressed in adults. However, it reappears transiently in association with myocardial injury such as myocardial infarction (4-6), hibernating myocardium (7), myocarditis (6,8,9), and dilated cardiomyopathy (10,11). Its site-specific expression suggests that tenascin-C plays important roles during tissue remodeling but also that it can serve as an indicator of myocardial disease activity.

Recently, we and other groups have reported increased serum tenascin-C in heart failure patients, reflecting the severity and progression of ventricular remodeling (12–15). Of particular interest is that patients with acute myocardial infarction with high serum levels of tenascin-C within 1 wk of infarction have a greater incidence of ventricular remodeling 6 mo later and a worse long-term prognosis

(16), indicating that tenascin-C can be a possible predictor of ventricular remodeling and poor prognosis after myocardial infarction. These considerations make it important to assess the expression of tenascin-C in the acute phase of myocardial infarction.

In previous animal studies on acute myocardial infarction induced by permanent ligation of a coronary artery, it was reported that tenascin-C appears transiently during the acute stage, plays several significant roles in myocardial tissue remodeling, and may be a potential candidate for molecular imaging (9,17). For clinical application of the imaging, it is essential to analyze the molecular dynamics in the model of myocardial ischemia and reperfusion that is the general scenario in the era of percutaneous coronary intervention in acute coronary syndrome.

The aim of this study was to explore spatial and temporal changes in the expression of tenascin-C after myocardial ischemia and reperfusion using ¹²⁵I-labeled anti-tenascin-C antibody (¹²⁵I-TNC-Ab) in a rat model of acute ischemia and reperfusion.

MATERIALS AND METHODS

Animal Model of Acute Ischemia and Reperfusion

All experimental procedures involving animals were conducted in accordance with the institutional guidelines set by the Institute for Experimental Animals, Kanazawa University Advanced Science Research Center. Ten- to 14-wk-old male Wistar rats (n =51) were anesthetized with an intraperitoneal administration of 40 mg of pentobarbital per kilogram of body weight and ventilated mechanically with room air. After left thoracotomy and exposure of the heart, a 7-0 polypropylene suture on a small curved needle was passed through the myocardium beneath the proximal portion of the left coronary artery (LCA), and both ends of the suture were passed through a small vinyl tube to make a snare. The suture material was pulled tightly against the vinyl tube to occlude the LCA. Myocardial ischemia was confirmed by regional cyanosis of the myocardial surface and ST-segment elevation on the electrocardiograph. Two series of experiments were performed. The first evaluated a 20-min interval of LCA occlusion and reperfusion, and the second evaluated a 30-min interval of LCA occlusion and reperfusion, to determine the distribution of tenascin-C expression. Reperfusion was obtained by release of the snare and was confirmed by a myocardial blush over the area at risk. The snare was left loose on the surface of the heart until repeated thoracotomy for reocclusion of the LCA just before sacrifice to identify the area at risk (18). Groups of animals with 20 min of occlusion were studied at 1 d (n = 6), 3 d (n = 5), and 7 d (n = 5)after reperfusion, and groups of animals with 30 min of occlusion were studied at 1 d (n = 6), 3 d (n = 6), 7 d (n = 5), 14 d (n = 6), and 28 d (n = 6) after reperfusion. At the time of the study, ¹²⁵I-TNC-Ab (1.0-2.5 MBq) was administered via a tail vein. In 6 rats with 30 min of ischemia and 3 d of reperfusion, 1.5-2.0 MBq of ¹²⁵I-labeled nonspecific antibody were injected. Three to 5 h afterward, 100-200 MBq of 99mTc-methoxyisobutylisonitrile (MIBI) were injected via a tail vein just after reocclusion of the proximal portion of the LCA for delineation of the area at risk. One minute later, the rat was euthanized and the heart was removed for analysis. The excised heart was rinsed in saline,

frozen in isopentane, cooled in dry ice, and embedded in methyl cellulose. Serial short-axis heart sections 20 μm thick were obtained on a cryostat to create a series of rings for autoradiography.

Biodistribution Study

Biodistribution was studied in rats with 30 min of ischemia and 3 d of reperfusion with injection of 1.5–2.0 MBq of 125 I-TNC-Ab. Groups of rats were euthanized at 1 h (n=4), 5 h (n=5), and 24 h (n=5) after tracer injection. Hearts (nonischemic area and infarcted area), other organs (lung, liver, spleen, kidney, and muscle), and blood were weighed and then counted for radioactivity to calculate the percentage injected dose per gram of tissue.

Radiolabeling of Anti-Tenascin C Antibody

Anti-tenascin-C mouse IgG Fab', a mouse monoclonal antibody against tenascin-C, clone 4F10TT, was raised by immunization of a tenascin-C-null mouse with purified human tenascin-C as described previously (6).

Anti–tenascin-C antibody was radiolabeled with ¹²⁵I by the chloramine-T method (*19*). Briefly, ¹²⁵I-sodium iodide solution (37 MBq/10 μL; Perkin Elmer) was added to 60 μL of antibody in phosphate-buffered saline (0.32 mg/mL). After mixing, 4 μL of chloramine-T aqueous solution (1 mg/mL) were added. After 15 min at room temperature, the reaction was quenched with 20 μL of Na₂H₂SO₅. The crude product was purified with a PD-10 column (GE Healthcare U.K., Ltd.) with saline as the eluate. The radiochemical purity of ¹²⁵I-TNC-Ab was determined by thin-layer chromatography, which was performed with silica plates (catalog no. 5553; Merck) and with saline as the developing solvent. Radiochemical purity was defined as the percentage of protein-bound activity, which was assessed by dividing counts at the thin-layer chromatography origin by total thin-layer chromatography counts.

As a nonspecific control antibody, mouse $F(ab')_2$ IgG1 (Beckman Coulter, Inc.) was reduced to Fab' with 50 mM 2-mercaptoethylamine in phosphate-buffered saline containing 10 mM ethylenediaminetetraacetic acid at 37°C for 1 h. Radiolabeling of the control antibody (Fab') with ^{125}I was performed as described above.

Dual-Tracer Autoradiography

Dual-tracer autoradiography of the left ventricular short-axis slices was performed for the assessment of ¹²⁵I-TNC-Ab uptake and ischemic area (^{99m}Tc-MIBI image). The first autoradiographic exposure on an imaging plate (BAS-MS; Fuji Film) was performed for 15–20 min to visualize the area at risk as expressed by ^{99m}Tc-MIBI distribution at 1–2 h after sacrifice. Three days later (12 half-lives of ^{99m}Tc), the second exposure was made for 7 d to image the distribution of ¹²⁵I-TNC-Ab.

Data Analysis

 125 I-TNC-Ab accumulation was evaluated in 3 myocardial slices at the mid–ventricular level spaced 1 mm apart from one another. The distribution of the tracers was determined by analysis of the digitized autoradiographs. The photostimulated luminescence in each pixel (100 \times 100 μm) was determined using a bioimaging analyzer (BAS-5000; Fuji Film). For quantitative analysis, the uptake values of each region of interest (ROI) were expressed as the background-corrected photostimulated luminescence per unit area (1 mm²). A background ROI was set adjacent to the left ventricle. Ischemic and normally perfused areas were

defined from the ^{99m}Tc-MIBI image, and these ROIs were applied to the ¹²⁵I-TNC-Ab images to evaluate the uptake of ¹²⁵I-TNC-Ab. An area of significant ¹²⁵I-TNC-Ab uptake was also defined manually as an ROI. The ¹²⁵I-TNC-Ab uptake ratio was calculated by dividing the uptake value in an ischemic area by that of a normally perfused area. The ratio of a ¹²⁵I-TNC-Ab uptake ROI to an ischemic ROI was defined as the percentage of the ¹²⁵I-TNC-Ab uptake area (*18*). All parameters in each rat were expressed as the average value obtained from the analysis of 3 representative slices.

Immunohistochemical Staining

Short-axis frozen sections adjacent to the slices for autoradiography were mounted on slides. These short-axis heart sections were washed with phosphate-buffered saline and stained with mouse anti-tenascin-C antibody 4F10TT, the same antibody used for autoradiography, using direct immunoperoxidase technique. For paraffin sections, the heart was fixed in 4% paraformaldehyde, embedded in paraffin, and immunostained as previously described (5). Briefly, after treatment with pepsin for 10 min for antigen retrieval, sections were incubated with anti-tenascin-C antibody 4F10TT and subsequently with peroxidase-conjugated antimouse IgG Fab' (Medical and Biological Lab Co., Ltd.). After washing, diaminobenzidine/H₂O₂ solution was used to demonstrate antibody binding. The site and distribution of the expression of tenascin-C were examined with the aid of the hematoxylin- and eosin-stained slice adjacent to the immunohistochemically stained slice.

Statistical Analysis

All results were expressed as mean \pm SD. Statistical analyses were performed using a Macintosh computer (Apple) with JMP software (version 5.0.1J; SAS Institute, Inc.). Groups were compared using the Tukey–Kramer method. A value of P less than 0.05 was considered statistically significant.

RESULTS

Radiolabeling

¹²⁵I-TNC-Ab was prepared with high radiochemical yield (89%). After purification by PD-10, ¹²⁵I-TNC-Ab showed a radiochemical purity of over 99%.

Area with 125I-TNC-Ab Uptake Versus Area at Risk

The percentages of 125 I-TNC-Ab uptake areas against areas at risk in rats with 20 min of ischemia at 1, 3, and 7 d after reperfusion were similar (59.5% \pm 10.4%, 52.9% \pm 4.0%, and 62.3% \pm 3.1%, respectively; not statistically significant) (Fig. 1).

In rats after 30 min of reperfusion, the percentages of 125 I-TNC-Ab uptake areas at 1, 3, 7, 14, and 28 d after reperfusion tended to decrease with longer reperfusion periods (70.2% \pm 8.2%, 63.7% \pm 4.3%, 63.5% \pm 3.7%, 61.0% \pm 14.3%, and 52.3% \pm 13.0%, respectively), but statistical significance was observed only when 1 d was compared with 28 d (P < 0.05) (Fig. 1).

When 125 I-TNC-Ab uptake areas against areas at risk were compared between rats with 20 and 30 min of ischemia, the uptake areas of rats with 30 min of ischemia were larger than those of rats with 20 min of ischemia only at 3 d after reperfusion (P < 0.05).

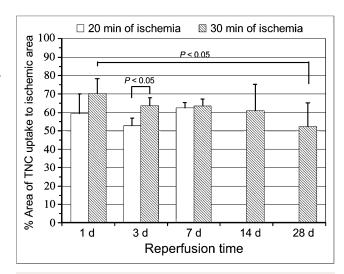

FIGURE 1. Time course of ¹²⁵I-TNC-Ab uptake area against area at risk (% area). In rats with 20 min of ischemia, area of tenascin-C uptake was similar among 1, 3, and 7 d after reperfusion. In rats with 30 min of ischemia, area was also similar among 1, 3, 7, 14 and 28 d except for significant difference only when day 1 was compared with day 28.

125I-TNC-Ab Uptake

In visual analysis, significant ¹²⁵I-TNC-Ab uptake was observed predominantly in the midmyocardial to endomyocardial layers in the area at risk in rats with 20 min of ischemia at 1 d after reperfusion, and the intensity increased at 3 d followed by faint uptake at 7 d. In rats with 30 min of ischemia, strong ¹²⁵I-TNC-Ab uptake was also observed in the midmyocardial to endomyocardial layers in the area at risk at 1 and 3 d after reperfusion, followed by moderate uptake at 7 and 14 d and weak uptake at 28 d (Fig. 2).

In the quantitative analysis, the 125 I-TNC-Ab uptake ratio of the rats with 20 min of ischemia was 1.81 ± 0.53 at 1 d after reperfusion and increased at 3 d (2.46 ± 0.79), followed by a significant reduction at 7 d (1.23 ± 0.17 , P<0.05 vs. 3 d). The uptake ratio of the rats with 30 min of ischemia at 1 and 3 d after reperfusion was equally high (2.99 ± 0.90 and 2.71 ± 0.80 , respectively); the uptake decreased at 7 and 14 d (1.94 ± 0.23 and 2.06 ± 0.37 , respectively) and then was weak at 28 d (1.47 ± 0.27 , P<0.005 vs. 1 d, P<0.05 vs. 3 d). When rats with 20 and 30 min of ischemia were compared, 125 I-TNC-Ab uptake in rats with 30 min of ischemia was higher at 1 d (P<0.05) and 7 d (P<0.001) after reperfusion but was similar at 3 d (Fig. 3).

¹²⁵I-labeled nonspecific antibody accumulated only slightly in the ischemic area (uptake ratio, 1.36 ± 0.27) in rats with 30 min of ischemia at 3 d after reperfusion. This uptake was significantly lower (P < 0.005) than that of ¹²⁵I-TNC-Ab (2.71 ± 0.80).

Biodistribution of 125I-TNC-Ab

As shown in Table 1, uptake of 125 I-TNC-Ab in the infarcted area was 0.53 ± 0.089 , 0.62 ± 0.13 , and $0.27 \pm$

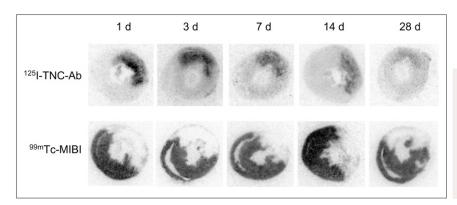

FIGURE 2. Autoradiography of ¹²⁵I-TNC-Ab and ^{99m}Tc-MIBI in rats with 30 min of ischemia. Intense ¹²⁵I-TNC-Ab uptake was observed predominantly in midmyocardial to endomyocardial layers at 1 and 3 d after reperfusion. Reduced but significant ¹²⁵I-TNC-Ab uptake persisted at 7 and 14 d, followed by obvious reduction of uptake at 28 d.

0.11 percentage injected dose per gram of tissue at 1, 5, and 24 h after tracer injection, respectively. Because of the rapid blood clearance of $^{125}\text{I-TNC-Ab}$ and good retention in infarcted areas, a decent infarcted area–to–blood ratio was obtained at 5 and 24 h after injection (1.85 \pm 0.14 and 4.8 \pm 1.0, respectively), and the infarcted area–to–lung ratio at 5 and 24 h after tracer injection was 1.97 \pm 0.19 and 4.9 \pm 1.2, respectively, suggesting feasibility for in vivo imaging. However, liver uptake that was relatively high but less than double the infarcted area was observed until 24 h.

Histopathologic Findings

The accumulation of ¹²⁵I-TNC-Ab seen on autoradiography corresponded closely to the area with positive

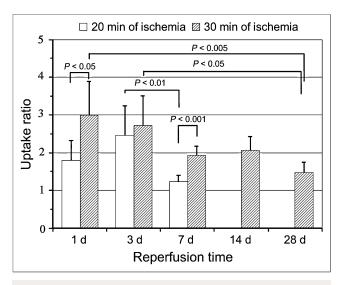

FIGURE 3. Time course of ¹²⁵I-TNC-Ab uptake ratio in rats with 20 and 30 min of ischemia. ¹²⁵I-TNC-Ab uptake ratio was calculated by dividing ¹²⁵I-TNC-Ab count density in area at risk by that of nonischemic area. In rats with 20 min of ischemia, ¹²⁵I-TNC-Ab uptake was significant at 1 d after reperfusion and peaked at 3 d, followed by marked reduction at 7 d. In rats with 30 min of ischemia, ¹²⁵I-TNC-Ab uptake ratio was highest at 1 and 3 d, followed by reduction at 7 and 14 d. Further reduction of uptake ratio was observed at 28 d.

immunohistopathologic staining by ¹²⁵I-TNC-Ab. Representative cases are shown in Figure 4A.

One to 3 d after 30 min of ischemia and reperfusion, coagulation necrosis of cardiomyocytes and severe inflammatory cell infiltration were apparent in the infarcted area. Tenascin-C deposition and inflammation were observed throughout the infarcted area. Especially strong staining was noted at the border zone. No tenascin-C expression was detected in the intact area (Fig. 4B). Necrotic tissue was gradually replaced by granulation tissue, with attenuation of inflammation. Tenascin-C deposition gradually decreased and had almost disappeared on day 28, when collagen fiber-rich scar tissue had formed in the injured lesion.

DISCUSSION

The present study demonstrated the feasibility of imaging targeted at tenascin-C expression and documented for the first time, to our knowledge, spatiotemporal profiling of tenascin-C expression after myocardial ischemia and reperfusion. In myocardium with 20 min of ischemia and reperfusion, significant tenascin-C expression was observed inhomogeneously but predominantly in the midmyocardial to endomyocardial layers within the area at risk at 1 d after reperfusion, and the expression peaked at 3 d, followed by a marked reduction of tenascin-C expression at 7 d. However, when the ischemia was prolonged to 30 min, the time course of the tenascin-C expression differed considerably; it peaked at 1 and 3 d after reperfusion, and a reduced but still significant expression persisted over 7-14 d, followed by an obvious decline in tenascin-C expression at 28 d. We surmise that in the model of ischemia and reperfusion, the duration of coronary artery occlusion or the severity of ischemia is the most potent factor determining the degree and time course of tenascin-C expression. Histopathologic examination also demonstrated similar results obtained from autoradiography. More prolonged tenascin-C immunostaining was observed in the model of 30 min of ischemia and reperfusion than in the model of 20 min of ischemia.

A previous immunohistopathologic study on rats with permanent coronary ligation demonstrated interstitial positive tenascin-C immunoreactivity in the border zone

| TABLE 1. Biodistribution of ¹²⁵ I-TNC-Ab | | |
|---|---|--|
| Time after intravenous administration | | |
| 1 h | 5 h | 24 h |
| 0.59 ± 0.069 | 0.33 ± 0.063 | 0.057 ± 0.020 |
| 0.22 ± 0.018 | 0.16 ± 0.026 | 0.059 ± 0.035 |
| 0.53 ± 0.089 | 0.62 ± 0.13 | 0.27 ± 0.11 |
| 0.97 ± 0.43 | 0.99 ± 0.28 | 0.34 ± 0.099 |
| 0.48 ± 0.39 | 0.32 ± 0.068 | 0.054 ± 0.012 |
| 0.67 ± 0.29 | 0.41 ± 0.039 | 0.089 ± 0.017 |
| 0.063 ± 0.052 | 0.077 ± 0.023 | 0.020 ± 0.0064 |
| 1.23 ± 0.71 | 0.87 ± 0.084 | 0.24 ± 0.11 |
| 0.91 ± 0.087 | 1.85 ± 0.14 | 4.8 ± 1.0 |
| 1.20 ± 0.71 | 1.97 ± 0.19 | 4.9 ± 1.2 |
| 0.69 ± 0.45 | 0.66 ± 0.16 | 0.82 ± 0.25 |
| | $\begin{array}{c} 1 \text{ h} \\ 0.59 \pm 0.069 \\ 0.22 \pm 0.018 \\ 0.53 \pm 0.089 \\ 0.97 \pm 0.43 \\ 0.48 \pm 0.39 \\ 0.67 \pm 0.29 \\ 0.063 \pm 0.052 \\ 1.23 \pm 0.71 \\ 0.91 \pm 0.087 \\ 1.20 \pm 0.71 \\ \end{array}$ | Time after intravenous administration 1 h 5 h 0.59 ± 0.069 0.33 ± 0.063 0.22 ± 0.018 0.16 ± 0.026 0.53 ± 0.089 0.62 ± 0.13 0.97 ± 0.43 0.99 ± 0.28 0.48 ± 0.39 0.32 ± 0.068 0.67 ± 0.29 0.41 ± 0.039 0.063 ± 0.052 0.077 ± 0.023 1.23 ± 0.71 0.87 ± 0.084 0.91 ± 0.087 1.85 ± 0.14 1.20 ± 0.71 |

Inf = infarcted area; norm = normal area.

Data are mean (±SD) percentage injected dose per gram of tissue.

between infarcted and intact areas at 1 d after ligation. Approximately 3 d after ligation, necrotic myocardium began to be replaced by granulation tissue, and tenascin-C immunoreactivity was observed at the marginal zone and at developing fronts of granulation tissue around necrotic cardiomyocytes (5). However, in the present study with ischemia and reperfusion, ¹²⁵I-TNC-Ab accumulation and tenascin-C immunostaining were scattered throughout but restricted within the ischemic area at 1 d after reperfusion. Three days after reperfusion granulation, tissues were formed intricately in the midmyocardial to endomyocardial layers, with a vague border, and tenascin-C immunoreactivity was observed rather widely around granulation tissue. This finding can be explained by the presence of scattered surviving foci of myocardial tissue in the infarcted area because of tissue salvage by reperfusion.

After myocardial infarction, tenascin-C is markedly but transiently upregulated during the early phase of tissue repair, is predominantly produced by interstitial fibroblasts, and is localized in the border zone between infarcted and viable myocardium (4,5). Tenascin-C may have a dual role in cardiac tissue repair and healing. Tenascin-C may loosen cardiomyocytes from the matrix, causing slippage of cardiomyocytes, and may facilitate inflammatory cell infiltration. Tenascin-C upregulates the transcription and activity of matrix metalloproteinases (20,21), thereby promoting degradation of the extracellular matrix and slippage of myocytes within the ventricular wall, resulting in an increased risk of ventricular thinning and dilatation. On the other hand, tenascin-C may increase matrix production, resulting in reinforcement of the cardiac matrix (5,6,22). A timely and proper degree of tenascin-C expression might

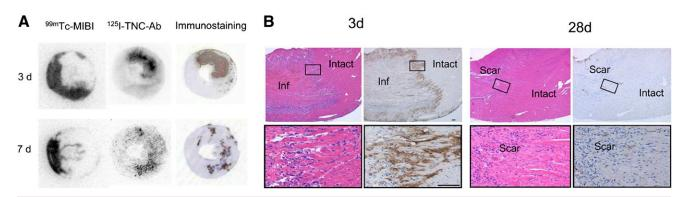

FIGURE 4. (A) Comparison of autoradiography of ¹²⁵I-TNC-Ab and immunostaining. Distribution of ¹²⁵I-TNC-Ab and immunoreactivity were well colocalized in both models at 3 and 7 d after 30 min of ischemia and reperfusion. (B) Tenascin-C expression in myocardium at 3 and 28 d after 30 min of ischemia and reperfusion (hematoxylin-eosin staining on left and immunostaining for tenascin-C on right). Images at bottom are enlargements of boxed areas in images at top. Three days after reperfusion, coagulation necrosis of cardiomyocytes and severe inflammatory cell infiltration were seen in infarcted area (left images), and tenascin-C deposition was seen in infarcted area but not in intact area (right images), with especially strong staining noted at border zone. Twenty-eight days after reperfusion, collagen-rich scar tissue had formed in injured area (left images), and tenascin-C staining had largely disappeared (right images). Bar = 100 μm; inf = infarcted area; intact = intact area; scar = scar tissue.

benefit myocardial tissue repair, whereas prolonged overexpression of tenascin-C might interfere with sound tissue repair and cause inappropriate reconstruction of the infarcted ventricle, resulting in so-called ventricular remodeling. In patients with acute myocardial infarction, the peak serum tenascin-C level at 5 d after infarction is an important independent predictor of prognosis. A higher tenascin-C level is associated with a greater risk of left ventricular remodeling at 6 mo after infarction, indicating that overexpression of tenascin-C may aggravate ventricular remodeling (16). Furthermore, Frangogiannis et al. revealed that, in patients with severe chronic ischemic heart disease, dysfunctional myocardial segments expressing more tenascin-C showed significantly better functional recovery after bypass surgery than did segments without tenascin-C expression. Expression of tenascin-C in the dysfunctional segment may suggest that active continuous fibrosis is in progress in that area and may be beneficial for surgical interventional revascularization therapy to prevent ventricular remodeling (7).

The application of targeted radionuclide imaging of regional tenascin-C expression as proposed in the present study holds the potential to quantify the extent, amount, and localization of tenascin-C expression in vivo and to relate pathophysiologic events to tissue repair and remodeling after severe myocardial ischemia. Furthermore, the proposed imaging approach would provide the opportunity to monitor novel therapeutic interventions directed toward the reduction of extracellular matrix remodeling after myocardial infarction. Although the current study demonstrated changes in spatiotemporal ¹²⁵I-TNC-Ab accumulation after myocardial ischemia and reperfusion, further study should investigate the relationship between the degree or temporal prolongation of ¹²⁵I-TNC-Ab uptake and ventricular dilatation or remodeling after myocardial infarction. In addition, assessments of whether interventional therapy to protect against myocardial damage and ventricular remodeling is related to changes in tenascin-C expression, and whether these really reflect the therapeutic effect, are also required.

In the present study, the anti-tenascin-C-antibody fragment was labeled so that the radioactivity would reveal inherent in vivo behaviors of the antibody fragment. The concordant spatial distribution of ¹²⁵I-TNC-Ab and immunohistochemical staining confirmed that the ¹²⁵I-TNC-Ab had bound to tenascin-C expressed in rat myocardium. Specific accumulation of ¹²⁵I-TNC-Ab in the myocardial area with ischemia and reperfusion was confirmed by a significantly lower accumulation of the nonspecific antibody in the area at risk.

For future clinical application as a SPECT agent, ¹²³I-TNC-Ab or ¹¹¹In-TNC-Ab is required. Labeling with ¹²³I can easily be performed in the same way as for ¹²⁵I, and ¹¹¹In labeling has already been achieved (*9,17*). Rapid blood clearance and retention of ¹²⁵I-TNC-Ab in the infarcted area, resulting in a decent target-to-blood ratio and good target-to-lung ratio, indicate the feasibility of in

vivo imaging at 5 h or later after tracer injection. However, relatively high liver uptake resulted in a low target-to-liver ratio (0.66 at 5 h and 0.82 at 24 h), suggesting that careful interpretation might be required for myocardial uptake adjacent to the liver.

CONCLUSION

The present study demonstrated the feasibility of targeted ¹²⁵I-TNC-Ab imaging for serial assessment of regional expression of tenascin-C after myocardial ischemia and reperfusion. The study also demonstrated the spatiotemporal expression pattern after 20 and 30 min of ischemia and reperfusion. The data from this study implied that, by allowing visualization of tenascin-C expression, radiolabeled TNC Ab imaging may be a noninvasive way to monitor myocardial injury and its repair process after ischemia and reperfusion.

ACKNOWLEDGMENTS

This study was supported in part by 2 grants-in-aid for scientific research (C-20591437 and 19590813) from the Ministry of Education, Culture, Sports, Science, and Technology, Japan; by a research grant for intractable diseases from the Ministry of Health, Labor and Welfare of Japan; and by a grant from the Japan Foundation for the Promotion of the International Medical Center of Japan.

REFERENCES

- White HD, Norris RM, Brown MA, Brandt PW, Whitlock RM, Wild CJ. Left ventricular end-systolic volume as the major determinant of survival after recovery from myocardial infarction. Circulation. 1987;76:44–51.
- Chung CY, Murphy-Ullrich JE, Erickson HP. Mitogenesis, cell migration, and loss of focal adhesions induced by tenascin-C interacting with its cell surface receptor, annexin II. Mol Biol Cell. 1996;7:883–892.
- Jones FS, Jones PL. The tenascin family of ECM glycoproteins: structure, function, and regulation during embryonic development and tissue remodeling. *Dev Dyn.* 2000;218:235–259.
- Willems IE, Arends JW, Daemen MJ. Tenascin and fibronectin expression in healing human myocardial scars. J Pathol. 1996;179:321–325.
- Imanaka-Yoshida K, Hiroe M, Nishikawa T, et al. Tenascin-C modulates adhesion of cardiomyocytes to extracellular matrix during tissue remodeling after myocardial infarction. *Lab Invest*. 2001;81:1015–1024.
- Imanaka-Yoshida K, Hiroe M, Yasutomi Y, et al. Tenascin-C is a useful marker for disease activity in myocarditis. J Pathol. 2002;197:388–394.
- Frangogiannis NG, Shimoni S, Chang SM, et al. Active interstitial remodeling: an important process in the hibernating human myocardium. *J Am Coll Cardiol*. 2002;39:1468–1474.
- Morimoto S, Imanaka-Yoshida K, Hiramitsu S, et al. Diagnostic utility of tenascin-C for evaluation of the activity of human acute myocarditis. *J Pathol*. 2005;205:460–467.
- Sato M, Toyozaki T, Odaka K, et al. Detection of experimental autoimmune myocarditis in rats by ¹¹¹In monoclonal antibody specific for tenascin-C. Circulation. 2002;106:1397–1402.
- Tamura A, Kusachi S, Nogami K, et al. Tenascin expression in endomyocardial biopsy specimens in patients with dilated cardiomyopathy: distribution along margin of fibrotic lesions. *Heart*. 1996;75:291–294.
- Tsukada B, Terasaki F, Shimomura H, et al. High prevalence of chronic myocarditis in dilated cardiomyopathy referred for left ventriculoplasty: expression of tenascin C as a possible marker for inflammation. *Hum Pathol*. 2009:40:1015–1022.

- Hessel MH, Bleeker GB, Bax JJ, et al. Reverse ventricular remodelling after cardiac resynchronization therapy is associated with a reduction in serum tenascin-C and plasma matrix metalloproteinase-9 levels. *Eur J Heart Fail*. 2007:9:1058–1063.
- Milting H, Ellinghaus P, Seewald M, et al. Plasma biomarkers of myocardial fibrosis and remodeling in terminal heart failure patients supported by mechanical circulatory support devices. *J Heart Lung Transplant*. 2008;27: 589–596.
- 14. Terasaki F, Okamoto H, Onishi K, et al; Study Group for Intractable Diseases by a Grant from the Ministry of Health, Labor and Welfare of Japan. Higher serum tenascin-C levels reflect the severity of heart failure, left ventricular dysfunction and remodeling in patients with dilated cardiomyopathy. Circ J. 2007;71:327–330.
- Fujimoto N, Onishi K, Sato A, et al. Incremental prognostic values of serum tenascin-C levels with blood B-type natriuretic peptide testing at discharge in patients with dilated cardiomyopathy and decompensated heart failure. J Card Fail. 2009;15:898–905.
- Sato A, Aonuma K, Imanaka-Yoshida K, et al. Serum tenascin-C might be a novel predictor of left ventricular remodeling and prognosis after acute myocardial infarction. J Am Coll Cardiol. 2006;47:2319–2325.

- Odaka K, Uehara T, Arano Y, et al. Noninvasive detection of cardiac repair after acute myocardial infarction in rats by 111 In Fab fragment of monoclonal antibody specific for tenascin-C. *Int Heart J.* 2008;49:481–492.
- Taki J, Higuchi T, Kawashima A, et al. Effect of postconditioning on myocardial ^{99m}Tc-annexin-V uptake: comparison with ischemic preconditioning and caspase inhibitor treatment. *J Nucl Med.* 2007;48:1301–1307.
- Wilbur DS, Hadley SW, Grant LM, Hylarides MD. Radioiodinated iodobenzoyl conjugates of a monoclonal antibody Fab fragment: in vivo comparisons with chloramine-T-labeled Fab. *Bioconjug Chem.* 1991;2:111–116.
- Kalembeyi I, Inada H, Nishiura R, Imanaka-Yoshida K, Sakakura T, Yoshida T. Tenascin-C upregulates matrix metalloproteinase-9 in breast cancer cells: direct and synergistic effects with transforming growth factor beta1. *Int J Cancer*. 2003; 105:53–60.
- Nishiura R, Noda N, Minoura H, et al. Expression of matrix metalloproteinase-3 in mouse endometrial stromal cells during early pregnancy: regulation by interleukin-1alpha and tenascin-C. Gynecol Endocrinol. 2005;21:111–118.
- Tamaoki M, Imanaka-Yoshida K, Yokoyama K, et al. Tenascin-C regulates recruitment of myofibroblasts during tissue repair after myocardial injury. Am J Pathol. 2005;167:71–80.